



## **A prospective study comparing whole-body skeletal X-ray survey with 18F-FDG-PET/CT, 18F-NaF-PET/CT and whole-body MRI in the detection of bone lesions in multiple myeloma patients**

Dyrberg, Eva; Hendel, Helle W; Al-Farra, Gina; Balding, Lone; Løgager, Vibeke B; Madsen, Claus; Thomsen, Henrik S

*Published in:*  
Acta Radiologica Open

*DOI:*  
[10.1177/2058460117738809](https://doi.org/10.1177/2058460117738809)

*Publication date:*  
2017


*Document version*  
Publisher's PDF, also known as Version of record

*Document license:*  
[CC BY-NC](#)

*Citation for published version (APA):*  
Dyrberg, E., Hendel, H. W., Al-Farra, G., Balding, L., Løgager, V. B., Madsen, C., & Thomsen, H. S. (2017). A prospective study comparing whole-body skeletal X-ray survey with 18F-FDG-PET/CT, 18F-NaF-PET/CT and whole-body MRI in the detection of bone lesions in multiple myeloma patients. *Acta Radiologica Open*, 6(10), 1-8. <https://doi.org/10.1177/2058460117738809>

# A prospective study comparing whole-body skeletal X-ray survey with <sup>18</sup>F-FDG-PET/CT, <sup>18</sup>F-NaF-PET/CT and whole-body MRI in the detection of bone lesions in multiple myeloma patients

Eva Dyrberg<sup>1,2</sup>, Helle W. Hendel<sup>2</sup>, Gina Al-Farra<sup>1</sup>, Lone Balding<sup>1</sup>, Vibeke B. Løgager<sup>1</sup>, Claus Madsen<sup>2</sup> and Henrik S. Thomsen<sup>1</sup>

Acta Radiologica Open  
6(10) 1–8  
© The Foundation Acta Radiologica  
2017  
Reprints and permissions:  
sagepub.co.uk/journalsPermissions.nav  
DOI: 10.1177/2058460117738809  
journals.sagepub.com/home/arr  
 SAGE

## Abstract

**Background:** For decades, the most widely used imaging technique for myeloma bone lesions has been a whole-body skeletal X-ray survey (WBXR), but newer promising imaging techniques are evolving.

**Purpose:** To compare WBXR with the advanced imaging techniques <sup>18</sup>F-fluorodeoxyglucose (FDG) positron emission tomography (PET)/computed tomography (CT), <sup>18</sup>F-sodium fluoride (NaF) PET/CT and whole-body magnetic resonance imaging (WB-MRI) in the detection of myeloma bone lesions.

**Material and Methods:** Fourteen patients with newly diagnosed multiple myeloma were prospectively enrolled. In addition to WBXR, all patients underwent FDG-PET/CT, NaF-PET/CT, and WB-MRI. Experienced specialists performed blinded readings based on predefined anatomical regions and diagnostic criteria.

**Results:** In a region-based analysis, a two-sided ANOVA test showed that the extent of detected skeletal disease depends on the scanning technique ( $P < 0.0001$ ). Tukey's multiple comparison test revealed that WB-MRI on average detects significantly more affected regions than WBXR ( $P < 0.005$ ), FDG-PET/CT ( $P < 0.0001$ ), and NaF-PET/CT ( $P < 0.05$ ). In a patient-based analysis, a Cochran's Q test showed that there are no significant differences in the proportion of patients with bone disease detected by the different scanning techniques ( $P = 0.23$ ). Determination of intrareader variability resulted in Kappa coefficients corresponding to moderate (FDG-PET/CT) and substantial agreement (WB-MRI, WBXR, NaF-PET/CT).

**Conclusion:** WB-MRI detects on average significantly more body regions indicative of myeloma bone disease compared to WBXR, FDG-PET/CT, and NaF-PET/CT. The lack of significance in the patient-based analysis is most likely due to the small number of study participants.

## Keywords

Multiple myeloma, bone imaging, <sup>18</sup>F-FDG, <sup>18</sup>F-fluoride, PET/CT, MRI, radiographic survey

Date received: 19 May 2017; accepted: 25 September 2017

## Introduction

The vast majority of myeloma patients develop bone lesions during their course of disease. Myeloma bone lesions are a major cause of morbidity and mortality, and complications include pathologic fractures, severe bone pain, and spinal cord compression. The presence of myeloma bone lesions has significant impact on

<sup>1</sup>Department of Radiology, Copenhagen University Hospital Herlev, Herlev, Denmark

<sup>2</sup>Department of Clinical Physiology and Nuclear Medicine, PET and Cyclotron, Copenhagen University Hospital Herlev, Herlev, Denmark

### Corresponding author:

Eva Dyrberg, Department of Radiology/Department of Clinical Physiology and Nuclear Medicine (PET and Cyclotron Unit), Copenhagen University Hospital Herlev and Gentofte, DK-2720 Herlev, Denmark.  
Email: edyrberg@hotmail.com



treatment strategy and the patients' performance status and survival (1,2).

A systematic review based on 32 studies compared modern imaging techniques with whole-body skeletal X-ray survey (WBXR) (3). The newer imaging methods included magnetic resonance imaging (MRI), computed tomography (CT), <sup>18</sup>F-fluorodeoxyglucose-positron emission tomography (FDG-PET), and FDG-PET combined with CT (FDG-PET/CT). The newer imaging methods detected up to 80% more myeloma bone lesions than WBXR. In only four out of the 22 studies that included MRI examinations was MRI performed as a whole-body scan (WB-MRI). None of the included studies investigated the diagnostic value of <sup>18</sup>F-sodium fluoride (NaF) PET/CT, reflecting the sparse literature on NaF-PET/CT application in myeloma patients.

Therefore, we undertook a comparative study of WBXR vs. FDG-PET/CT, NaF-PET/CT, and WB-MRI in the detection of bone lesions in newly diagnosed myeloma patients.

## Material and Methods

### Participants

The study protocol was approved by the regional ethics committee (approval number H-3-2012-022), and the study participants were prospectively enrolled in the period from October 2012 to August 2015. Written informed consent was obtained from all participants.

The study population consisted of 14 patients (seven women, seven men; mean age = 68 years; age range = 53–87 years) with newly diagnosed multiple myeloma diagnosed according to standard criteria (4). One additional patient was recruited, but could not complete the MRI scanning and was excluded, as the patient decided not to undergo further project scans.

Exclusion criteria were: bone metabolism disorder; other malignancy within the last ten years; claustrophobia; overweight exceeding the scanning capacity (>195 kg); allergy to iodinated contrast media; estimated glomerular filtration rate < 45 mL/min; and contraindications for MRI. The project scans were performed in random order, within an average of 14 days (range = 3–33 days) from the WBXR.

All imaging was performed before initiation of any chemotherapy. Some patients (5/14) had initiated steroid within 20 days of imaging.

### WBXR data acquisition

WBXR was performed using a standard X-ray unit (DX Digital Diagnost 2.1.4 2012, Philips Healthcare, Best, The Netherlands). The WBXR comprised

18 conventional radiographs of the entire skeleton: skull (two planes); cervical/thoracic/lumbar spine (two planes); chest; pelvis; upper arms; thigh bones; forearms; and lower legs.

Total acquisition time was approximately 40 min and the average radiation dose was approximately 1 mSv.

### <sup>18</sup>F-FDG-PET/CT data acquisition

The patients were fasting 5 h before the intravenous tracer injection; the scanning (Either Gemini TF, Philips Healthcare, Best, The Netherlands or Biograph mCT 64 S, Siemens Healthcare, Munich, Germany based on availability) was performed 1 h ± 10 min post injection. The average <sup>18</sup>F-FDG dosage was 353 MBq (range = 213–400 MBq).

First the CT scan was obtained, then immediately after the PET emission scan. The patients were positioned supine head-first with arms above the head. Images were obtained from the top of the skull to just below the knees. Total scan time was 15–20 min.

The first three participants underwent a low-dose CT scan. Due to a change in our CT protocol, the remaining study participants underwent a diagnostic CT with intravenous iodinated contrast. The total radiation dose from the FDG-PET/CT scan was approximately 8 mSv (performed with low-dose CT) and approximately 16 mSv (performed with diagnostic CT).

One study participant did not show up for the FDG-PET/CT scanning, but completed the other project scans. Further technical details are given in Table 1.

### <sup>18</sup>F-NaF-PET/CT data acquisition

The scanning (Either Gemini TF, Philips Healthcare or Biograph mCT 64 S, Siemens Healthcare based on availability) was performed 30 min after the intravenous administration of <sup>18</sup>F-NaF with an average dose of 200 MBq (range = 198–213 MBq) without any special patient preparations beforehand. All CT scans were performed as a low-dose CT.

Patients were positioned supine head-first with arms above the head. Images were obtained from the top of the skull to just below the knees. The total scan time was approximately 15 min. The total radiation dose from the NaF-PET/CT scan was approximately 8 mSv. Further technical details are given in Table 1.

### MRI data acquisition

WB-MRI was performed on either a whole-body 1.5-T MRI Achieva with a Q-body coil (Philips Healthcare) with a Q-body coil (participants 1–5) or a whole-body 3.0-T MRI (Ingenia; Philips Healthcare) with a

**Table 1.** PET/CT examination protocols.

Scanner	Philips Gemini TF 16 slices	Siemens Biograph mCT64 64 slices
<b>PET</b>		
FDG-PET		
Bed positions (n)	8	6
Time per bed position (min)	2	2
NaF-PET		
Bed positions (n)	15	10
Time per bed position (min)	1	1
FOV (mm)	180	210
Overlap (mm)	90	40
Matrix size	144 × 144	400 × 400
Pixel size (mm)	4	2.04
Reconstruction	BLOB-OS-TF	TrueX + TOF 4i21s
<b>CT</b>		
CT low-dose:		
Tube voltage product (kV)	140*	120*
Tube current time product (mAs)	20*	40*
CT diagnostic:		
Tube voltage product (kV)	120*	120*
Tube current time product (mAs)	250*	200*
Matrix size	512 × 512	512 × 512
Pixel size (mm)	1.17	0.91
Field of view (mm)	500	500
Reconstructed slice (mm)	3	3
Thickness increment (mm)	1.5	3

\*Reference dose CareDose4D.

dedicated phased array coil (participants 6–14) based on availability. The examination protocol consisted of coronal T1, STIR-weighted images, and axial diffusion-weighted images (DWI) b1000. In addition, DWI b0 and sagittal T1 of the vertebral spine were obtained in study participants 6–14.

The patients were positioned supine head-first with arms along the body. The isocenter of the magnet was focused on the forehead. Images were obtained from the top of the skull to the feet. The total scan time was approximately 1 h. Further technical details can be found in Tables 2 and 3.

### Image evaluation

Experienced specialists in the field of radiology and nuclear medicine interpreted the images. The primary readings were performed after the inclusion of the last participant and within a short period of time. Secondary readings were later performed to determine intra reader variability.

**Table 2.** MRI examination protocol. 1.5T Philips Achieva, Q-body coil.

	Coronal STIR	Coronal T1	Axial DWI b = 1000 s/mm <sup>2</sup>
Pulse sequence	IR	TSE	DWIBS
Repetition time (ms)	2444	537	3089
Echo time (ms)	64	18	65
Flip angle (°)	90	90	90
Field of view (mm)	530 × 209	530 × 209	530 × 216
Acquisition matrix	336 × 120	208 × 287	108 × 43
Slices (n)	30	30	44
Thickness (mm)	6	6	6

IR, inversion recovery; TSE, turbo spin echo; DWIBS, diffusion-weighted whole-body imaging with body background signal suppression.

Each reader performed the evaluations blinded to other imaging results as well as to the patient's clinical condition. The reader assessed whether myeloma indicative bone lesions were present in eight predefined

**Table 3.** MRI examination protocol. 3.0T Philips Ingenia, dedicated phased array coil.

	Coronal STIR	Coronal T1	Sagittal T1 columna totalis	Axial DWI b = 0, 1000 s/mm <sup>2</sup>
Pulse sequence	IR	TSE	TSE	DWIBS
Repetition time (ms)	7794	500	428	9371
Echo time (ms)	71	6.4	16	65
Flip angle (°)	90	90	90	90
Field of view (mm)	470 × 287	480 × 279	450 × 210	550 × 319
Acquisition matrix	312 × 187	320 × 216	298 × 168	124 × 63
Slices (n)	36	35	11	55
Thickness (mm)	7	7	5	5

IR, inversion recovery; TSE, turbo spin echo; DWIBS, diffusion-weighted whole-body imaging with body background signal suppression.

skeletal body regions covered by all scanning techniques: (i) skull; (ii) ribs; (iii) pelvis; (iv) cervical spine; (v) thoracic spine; (vi) lumbar spine; (vii) long bones (upper arms and thighs); and (viii) other regions (shoulder blades, breast bone, collar bones).

As in a previous study by Narquin et al. (5), the radiographic evaluation was based on the Lodwick classification system of bone destruction. We considered Lodwick classification type 1b/1c (punch-out lesion with distinct/indistinct border), 2 (moth-eaten pattern), and 3 (permeative pattern) indicative of osteolytic myelomatous bone disease (6).

The MRI evaluation was based on the combined findings on T1-weighted (T1W) images, STIR-weighted images, and DWI as described in *Bone Marrow MRI* by Mouloupoulos and Koutoulidis, with the typical pattern of focal myeloma lesions being hypointense on T1, hyperintense on STIR, and with high intensity on DWI (7). The PET/CT scans were initially analyzed according to criteria described by Mesguich et al. (8). However, the most recent imaging criteria from the International Myeloma Working Group (IMWG) state that PET uptake alone is not adequate to diagnose a myeloma bone lesion and that a correlated CT finding of an osteolytic bone destruction is required (4). Therefore, we modified the primary FDG-PET/CT analysis to the new criteria as this was possible due to separate recording of the FDG-PET and CT findings. A parallel modification was possible with the secondary NaF-PET/CT reading only, and for that reason this analysis was included in the statistical analyses.

### Statistical analysis

A Cochran's Q test was performed for a patient-based analysis, testing whether there are differences in the proportion of patients detected with bone disease by each scanning technique. The patient with the missing

FDG-PET/CT was excluded from the Cochran's Q-test, as the test cannot handle a missing observation.

A two-sided ANOVA test was performed for a region-based analysis, testing whether there are differences between the average numbers of affected regions detected by each scanning technique. Subsequently, Tukey's multiple comparison test was conducted to test for pairwise differences. The missing FDG-PET/CT scan was taken into account in both tests.

The null hypothesis for the tests was that there are no differences in the outcomes of the scanning techniques. A *P* value < 0.05 was considered the level of significance.

Intrareader variability was determined calculating Kappa coefficients. The analyses were performed using the statistical software package "R".

### Results

The scanning technique that diagnosed the largest proportion of the patients with myeloma bone disease was WB-MRI (Table 4). However, a Cochran's Q test showed that there were no significant differences in the proportion of patients with bone disease detected by the four scanning techniques (*P* = 0.23).

Table 5 depicts for each scanning modality the number of detected regions with bone disease per patient. A two-sided ANOVA test showed that the extent of bone disease depends on the scanning technique (*P* < 0.0001). Compared to the WBXR, FDG-PET/CT detects on average one less affected region per patient, whereas NaF-PET/CT detects on average 0.6 more affected regions and WB-MRI 2.6 more.

Tukey's multiple comparison test showed that WB-MRI on average detects significantly more affected regions compared to WBXR (*P* < 0.005), FDG-PET/CT (*P* < 0.0001), and NaF-PET/CT (*P* < 0.05). All other pairwise comparisons were non-significant.

**Table 4.** Proportion of patients with bone disease per modality.

	WBXR	NaF-PET/CT	FDG-PET/CT	WB-MRI
Proportion of patients with bone disease:	8/14	10/14	6/13*	11/14
Cohran's Q test:				
$P = 0.23$				

\*One patient did not have a FDG-PET/CT scan performed.

**Table 5.** Number of affected regions per patient per modality.

Patient no.	WBXR	NaF-PET/CT	FDG-PET/CT	WB-MRI
1	3	0	1	7
2	0	0	0	6
3	2	3	0	4
4	8	8	NA*	7
5	0	2	0	7
6	3	6	0	8
7	3	4	1	7
8	3	3	1	0
9	5	8	2	8
10	0	1	0	0
11	6	5	4	8
12	0	0	0	0
13	0	0	0	1
14	0	1	4	6
Total	33	41	13	69
Two-sided ANOVA	0	0.57	-1.03	2.57
$(P < 0.0001)$				
Effect estimates:				

Patients 1, 4, 8, 9, and 11 initiated steroid treatment within 20 days of imaging.

\*One patient did not have a FDG-PET/CT scan performed.

With regard to the anatomical distribution of the affected regions, WB-MRI outscored the other imaging techniques in all anatomical areas except in the skull, where WBXR detects myeloma disease in the largest proportion of patients (Table 6).

No extramedullary myeloma disease (EMD) was detected in any of the patients.

Determination of intrareader variability resulted in Kappa coefficients corresponding to moderate (FDG-PET/CT) and substantial agreement (WB-MRI, WBXR, NaF-PET/CT) in both the patient and region level analyses (Table 7).

## Discussion

Accurate detection of myeloma bone lesions is crucial for treatment planning and patient prognosis, and

**Table 6.** Anatomical distribution of the total number of affected regions per imaging technique.

	WBXR	NaF-PET/CT	FDG-PET/CT	WB-MRI
Patients (n)	14	14	13*	14
Anatomical regions:				
Cervical spine	3	3	0	9
Thoracic spine	1	6	3	10
Lumbar spine	3	6	0	10
Skull	8	3	0	4
Pelvis	5	6	1	10
Ribs	2	8	4	10
Long bones: upper arms and thighs	7	5	4	8
Other: shoulder blades, breast bone, collar bones	4	4	1	8
Total	33	41	13	69

\*One patient did not have a FDG-PET/CT scan performed.

increasingly important with the development of new treatment strategies.

At WBXR, an X-ray beam is projected through the body and absorbed in varying degrees in the different tissues, thereby allowing an image to be detected. Myeloma bone lesions typically appear as well-defined small “punched-out” lesions, representing bone destruction and replacement of marrow cells with plasma cells (Fig. 1a) (9). However, the use of WBXR can result in an underestimation of the extent of bone disease, since typically 70% or more of the bone tissue needs to be destroyed before a focal osteolytic lesion becomes apparent (2).

In PET/CT imaging, a radioactive tracer is administered intravenously. Subsequently, the PET camera detects tissues with increased tracer uptake and the CT component allows precise anatomical localization of these areas. The most widely used PET tracer FDG accumulates in metabolically active cells with high glucose demand, including malignant cells (Fig. 1b). The PET tracer NaF is bone-specific and accumulates in bones reflecting bone modelling and regional blood flow. In osteolytic bone lesions, NaF accumulates in



**Table 7.** Intrareader variability.

Imaging method	Patient no.	Patient level analysis	Region level analysis
		Kappa coefficients (95% CI)	Kappa coefficients (95% CI)
WB-MRI	14	0.76 (0.30–1.00)	0.64 (0.49–0.78)
FDG-PET/CT	13	0.55 (0.11–1.00)	0.44 (0.21–0.66)
NaF-PET/CT*	14	0.66 (0.22–1.00)	0.66 (0.52–0.80)
WBXR	14	0.72 (0.36–1.00)	0.78 (0.65–0.91)

\*Calculation is based on image reading criteria described by Mesguich et al. (8).



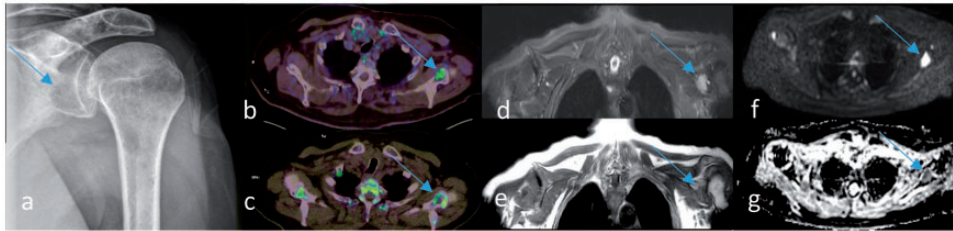

**Fig. 1.** A 71-year-old man with newly diagnosed multiple myeloma. A lesion in the glenoid cavity of scapula bone is detected by all four imaging techniques (arrows). (a) Whole-body X-ray: a “punched-out” lesion. (b) FDG-PET/CT: accumulation of FDG representing the lesion. (c) NaF-PET/CT: accumulation of NaF in the rim of the lesion. (d–g) Whole-body 3T MRI: the lesion is detected on all four MRI sequences: (d) hyperintense on coronal STIR, (e) hypointense on coronal T1W imaging, (f) high signal intensity on axial DWI b1000, and (g) low signal intensity on axial ADC. ADC value is  $1.05 \times 10^{-3} \text{ mm}^2/\text{s}$  (SD = 0.11).



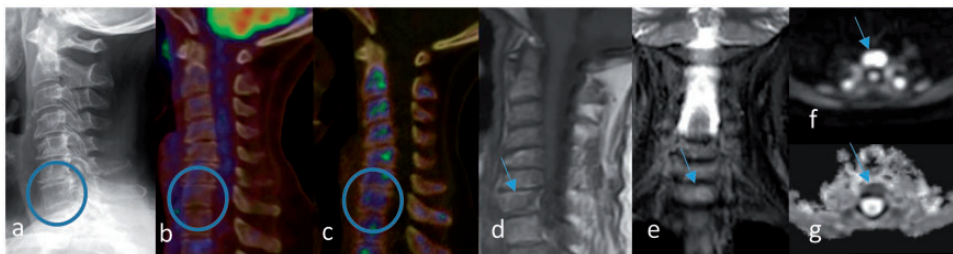

**Fig. 2.** A 61-year-old woman with newly diagnosed multiple myeloma. A lesion in the body of C7 is detected on whole-body 3T MRI only (arrows). No C7 lesion is detected on (a) whole-body X-ray, (b) FDG-PET/CT, or (c) NaF-PET/CT (circles). The C7 lesion is detected on all four MRI sequences with findings indicative of a myeloma bone lesions (arrows): (d) hypointense on coronal T1W imaging, (e) hyperintense on coronal STIR, (f) high signal intensity on DWI b1000, and (g) low signal intensity on axial ADC. ADC value is  $0.52 \times 10^{-3} \text{ mm}^2/\text{s}$  (SD = 0.1).

the rim of the lesions corresponding to osteoblast activity (Fig. 1c) (10–12).

MRI is based on radio waves and magnetic fields and is, as opposed to WBXR and PET/CT, radiation-free. Advances in the MRI technology have enabled the acquisition of WB-MRI images and DWI. Conventional MRI images can detect replacement of the normal bone marrow by tumor cells regardless of the degree of bone destruction (7). DWI provides functional information based on the fact that tumor tissue has limited diffusion of water and appears as high signal-intensity regions (Fig. 1d–g) (13).

The differences in the physical and technical principles behind the imaging modalities can explain the discrepancy in their diagnostic performances. Fig. 2 shows a myeloma lesion in the body of C7 detected on WB-MRI only.

The lack of an ideal reference standard is a limitation in diagnostic studies. Ideally, biopsies of all suspected myeloma bone lesions (and theoretically of non-involved bone too) should be performed to histologically confirm the image findings. However, this was neither practically nor ethically possible. In this study, all image findings are considered indicative of myeloma

bone disease and detection rates are compared as in previous studies (14–17).

This study shows that WB-MRI, on average, detects significantly more regions with myeloma bone disease than WBXR, FDG-PET/CT, and NaF-PET/CT. The sparsely investigated NaF-PET/CT is not superior, but equivalent to WBXR. A comparison of the anatomical distribution of the bone disease showed that WB-MRI outcores the other imaging techniques in all regions apart from the skull region, where WBXR detects the largest proportion of patients with myeloma bone disease. This is in line with previous descriptions of WBXR as being particularly sensitive in the skull and the extremities and is explained by the lack of overlapping structures in these regions (2).

The small number of included study participants most likely caused the lack of significance in the patient-based analysis. The difficulties with the recruitment of study participants were probably due to a low disease incidence combined with a comprehensive project-scanning regime.

The relatively long inclusion period had the consequence that not all WB-MRI and PET/CT were obtained on the exact same scanner and with the precise same scanning protocol during the whole period. However, all MRI scans were obtained as whole-body scans, and the convincing MRI results in regard to number of affected regions per patient seem independent of the MRI scanner used. In addition, all FDG-PET findings had correlated CT findings both when low dose CT and diagnostic CT were performed, and therefore the change of CT protocol did not influence the FDG-PET/CT results. We therefore believe that these minor technical differences did not influence the overall results.

Studies elucidating the value of NaF-PET/CT in multiple myeloma patients are limited. The NaF-PET/CT results in this study are not convincing and thereby in line with other recently published prospective studies (10,12). A challenge for NaF-PET/CT is that NaF accumulates in the rim of the osteolytic lesions, which can make the detection of smaller myeloma lesions difficult. In addition, the NaF accumulation represents a secondary osteoblastic reaction to the myeloma cells in the bone marrow, and therefore might not be visible at an early stage.

Five of the study participants had initiated steroid therapy at the time of imaging (< 20 days). As known from treatment monitoring studies in other diseases, corticosteroids may result in decreased FDG uptake representing decreased bone marrow activity after successful treatment (18–20). Similarly, lower signal intensities and higher ADC values have been observed after steroid treatment on DWI MRI (21). In daily clinical practice, however, myeloma patients have often

initiated steroid therapy at time of imaging due to their clinical condition. Hence, this study reflects daily clinical practice and the setting to which the results will be applied. Future studies are needed to investigate the influence of steroid on FDG-PET/CT and DWI MRI in myeloma patients.

FDG PET/CT may lead to false-negative results in the presence of skull lesions, due to physiologically high FDG uptake in the brain. Both FDG-PET/CT and WB-MRI can detect EMD. The identification of EMD is important, as it identifies patients with an inferior prognosis (2). However, no EMD was detected in this study.

In line with Regelink et al., we found that WB-MRI outscored both WBXR and FDG-PET/CT, indicating that WB-MRI is a valuable alternative as imaging technique in newly diagnosed myeloma patients (3). A determination of the intrareader variability in this study resulted in Kappa coefficients at the favorable end of the scale underlining that the image analyses are reliable.

In conclusion, WB-MRI detects on average significantly more regions indicative of myeloma bone disease compared to WBXR, FDG-PET/CT, and NaF-PET/CT. The sparsely investigated NaF-PET/CT is not superior, but equivalent to, the current standard WBXR.

## Acknowledgments

The authors thank all the patients who participated in the study. The authors also thank research nurse Jytte Kock, who was responsible for the recruitment of study participants, senior radiographer Jakob M. Møller, who was responsible for the MRI protocol, and statistician Stig Schou Mortensen, who provided statistical support.

## Declaration of conflicting interests

The author(s) declared no potential conflicts of interest with respect to the research, authorship, and/or publication of this article.

## Funding

The author(s) received no financial support for the research, authorship, and/or publication of this article.

## References

1. Pratt G, Morris TC. Review of the NICE guidelines for multiple myeloma. *Int J Lab Hematol* 2016;39:3–13.
2. Walker RC, Jones-Jackson L, Bartel T, et al. Imaging of multiple myeloma, solitary plasmacytoma, MGUS, and other plasma cell dyscrasias. In: Roodman GD (ed.) *Myeloma Bone Disease*, 1st ed. New York, NY: Humana Press, 2010, pp.15–46.
3. Regelink JC, Minnema MC, Terpos E, et al. Comparison of modern and conventional imaging techniques in establishing multiple myeloma-related bone disease: a systematic review. *Br J Haematol* 2013;162:50–61.
4. Rajkumar SV, Dimopoulos M, Palumbo A, et al. International Myeloma Working Group updated criteria



- for the diagnosis of multiple myeloma. *Lancet Oncol* 2014;15:e538–548.
5. Narquin S, Ingrand P, Azais I, et al. Comparison of whole-body diffusion MRI and conventional radiological assessment in the staging of myeloma. *Diagn Interv Imaging* 2013;94:629–636.
  6. Morley N, Imran O. Imaging evaluation of musculoskeletal tumors. In: Peabody TD, Attar S (eds) *Orthopaedic Oncology*, 1st ed. Chicago, IL: Springer International Publishing, 2014, pp.9–29.
  7. Mouloupoulos LA, Koutoulidis V. Bone Marrow MRI. 1st ed. Milan: Springer-Verlag Italia, 2015.
  8. Mesguich C, Fardanesh R, Tanenbaum L, et al. State of the art imaging of multiple myeloma: Comparative review of FDG PET/CT imaging in various clinical settings. *Eur J Radiol* 2014;83:2203–2223.
  9. Ferraro R, Agarwal A, Martin-Macintosh EL, et al. MR imaging and PET/CT in diagnosis and management of multiple myeloma. *Radiographics* 2015;35:438–454.
  10. Sachpekidis C, Goldschmidt H, Hose D, et al. PET/CT studies of multiple myeloma using 18F-FDG and 18F-NaF: Comparison of distribution patterns and tracers' pharmacokinetics. *Eur J Nucl Med Mol Imaging* 2014;41:1343–1353.
  11. Kristensen B, Bartram P, Winkler C. Knoglesystemet. In: Christensen CB, Loft A, Hesse B (eds) *Klinisk Nuklearmedicin*, 2nd ed. København: Gads Forlag, 2011, pp.137–139.
  12. Ak İ, Onner H, Akay OM. Is there any complimentary role of F-18 NaF PET/CT in detecting of osseous involvement of multiple myeloma? A comparative study for F-18 FDG PET/CT and F-18 FDG NaF PET/CT. *Ann Hematol* 2015;94:1567–75.
  13. Padhani AR, Koh D-M, Collins DJ. Whole-body diffusion-weighted MR imaging in cancer: current status and research directions. *Radiology* 2011;261:700–718.
  14. Nanni C, Zamagni E, Farsad M, et al. Role of 18F-FDG PET/CT in the assessment of bone involvement in newly diagnosed multiple myeloma: Preliminary results. *Eur J Nucl Med Mol Imaging* 2006;33:525–31.
  15. Nanni C, Zamagni E, Cavo M, et al. 11C-choline vs. 18F-FDG PET/CT in assessing bone involvement in patients with multiple myeloma. *World J Surg Oncol* 2007;5:68.
  16. Baur-Melnyk A, Buhmann S, Becker C, et al. Whole-body MRI versus whole-body MDCT for staging of multiple myeloma. *Am J Roentgenol* 2008;190:1097–1104.
  17. Giles SL, deSouza NM, Collins DJ, et al. Assessing myeloma bone disease with whole-body diffusion-weighted imaging: comparison with x-ray skeletal survey by region and relationship with laboratory estimates of disease burden. *Clin Radiol* 2015;70:614–621.
  18. Basu S, Asopa RV, Baghel NS. Early documentation of therapeutic response at 6 weeks following corticosteroid therapy in extensive sarcoidosis promise of FDG-PET. *Clin Nucl Med* 2009;34:689–690.
  19. Kaira K, Ishizuka T, Yanagitani N, et al. Value of FDG positron emission tomography in monitoring the effects of therapy in progressive pulmonary sarcoidosis. *Clin Nucl Med* 2007;32:114–116.
  20. Muto G, Yamashita H, Takahashi Y, et al. Large vessel vasculitis in elderly patients: early diagnosis and steroid-response evaluation with FDG-PET/CT and contrast-enhanced CT. *Rheumatol Int* 2014;34:1545–1554.
  21. Kamper L, Haage P, Brandt AS, et al. Diffusion-weighted MRI in the follow-up of chronic periaortitis. *Br J Radiol* 2015;88:20150145.