



Anogenital Verrucous Carcinoma—A case report

Trøstrup, Hannah; Matzen, Steen H.

Published in:
International Journal of Surgery Case Reports

DOI:
[10.1016/j.ijscr.2018.11.017](https://doi.org/10.1016/j.ijscr.2018.11.017)

Publication date:
2019

Document version
Publisher's PDF, also known as Version of record

Document license:
[CC BY](#)

Citation for published version (APA):
Trøstrup, H., & Matzen, S. H. (2019). Anogenital Verrucous Carcinoma—A case report. *International Journal of Surgery Case Reports*, 54, 7-9. <https://doi.org/10.1016/j.ijscr.2018.11.017>



Anogenital Verrucous Carcinoma—A case report

Hannah Trøstrup*, Steen H. Matzen

Department of Plastic Surgery and Breast Surgery, Zealand University Hospital, Roskilde, Denmark

ARTICLE INFO

Article history:

Received 27 September 2018

Received in revised form 23 October 2018

Accepted 10 November 2018

Available online 27 November 2018

Keywords:

Anogenital verrucous carcinoma

Squamous cell cancer variant

Case report

ABSTRACT

INTRODUCTION: Verrucous carcinoma is an uncommon variant of low-grade squamous cell malignancy with a low malignant potential but a high risk of recurrence.

PRESENTATION OF CASE: We report a case of a Human Papilloma Virus negative local verrucous carcinoma in the perianal area of a 45-year old otherwise healthy female. The tumor presented clinically as a persistent genital wart not responding to usual dermatologic local therapy. The patient was referred to the Department of Plastic Surgery and Breast Surgery after primary excision in a private practice setting of a general surgeon. Three months later, further excision revealed local lichen sclerosis inflammatory changes in close proximity to the excision scar.

DISCUSSION: Due to the low occurrence of verrucous carcinoma in the perianal area, no guidelines are available for the management of this disease. Conflicting reports on the etiology and the nomenclature and classifications of verrucous carcinomas exist.

CONCLUSION: Avoid pitfalls in the diagnosis of a rare variant of squamous cell cancer with a high recurrence ratio: Common genital warts not responding to ordinary local antimitotic Podophyllotoxin treatment require biopsy to exclude verrucous carcinoma. Follow-up is recommended at a 3–6 months interval due to the relative high risk of relapse.

© 2018 The Authors. Published by Elsevier Ltd on behalf of IJS Publishing Group Ltd. This is an open access article under the CC BY license (<http://creativecommons.org/licenses/by/4.0/>).

1. Introduction

Verrucous carcinomas are rare, low-grade warty exophytic squamous cell carcinomas (SCC). Verrucous carcinomas were first described by Ackermann in 1948 in the oral pharynx. However, the lesions can also be located to the larynx or plantar surface of the foot (epithelioma cuniculatum or carcinoma cuniculatum). In the anogenital region, the tumor may present as condyloma accuminatum, common genital warts. Dawson et al. described for the first time anorectal giant condyloma accuminatum in 1965 [1]. A morphologically alike tumour in the anogenital area is the rare sexually transmitted disease Giant Condylomata of Buschke and Lowenstein tumour (BLT), which was first described in 1925 [2]. It is believed to account for 5–16% of all penile carcinomas [3]. It is not clear whether VC and BLT belong to the same entity of tumours or not.

Due to the low incidence, no estimates of cutaneous presentations of verrucous carcinomas of the anogenital area exists. It is more common in middle-aged white individuals, predominantly males [4] or in immunocompromised patients. In females, it is more often localised to the vulva, whereas perianal verrucous tumours

are more seldom. Lichen sclerosis (LS) may predispose to verrucous carcinomas [5,6].

Histopathologically, the tumor grows locally in a papillary manner, destructing surrounding tissue, but distant metastases are uncommon. Pushing tumour margins as opposed to infiltrating margins as seen in SCC is described histopathologically. Early, radical excision is crucial.

2. Case

A 45-year old unmarried heterosexual, otherwise healthy and non-smoking female with no previous history of cancer, diabetes or lichen sclerosis was referred to the Department of Breast and Plastic Surgery for reexcision of a histopathologically verified 20 mm x 10 mm perianal verrucous carcinoma. The resection base margin was not free, so the patient was referred to Dep. of Plastic Surgery for further surgical intervention and follow-up. Histopathologically, there was some discussion whether the tumor excised prior to admission should be described as a verrucous carcinoma or a Buschke Loewenstein tumour. However, since no Human Papilloma Virus (HPV) could be found in the tissue by immunohistochemical staining, the final conclusion was verrucous carcinoma of the anogenital area (Fig. 1).

The tumour had been present and growing for 3 months. As local treatment by Podophyllotoxin failed to treat the lesion, the

* Corresponding author at: Department of Plastic Surgery and Breast Surgery, Zealand University Hospital, 4000, Roskilde, Denmark.

E-mail addresses: htrostrup@gmail.com, htro@regionsjaelland.dk (H. Trøstrup).

<https://doi.org/10.1016/j.ijscr.2018.11.017>

2210-2612/© 2018 The Authors. Published by Elsevier Ltd on behalf of IJS Publishing Group Ltd. This is an open access article under the CC BY license (<http://creativecommons.org/licenses/by/4.0/>).

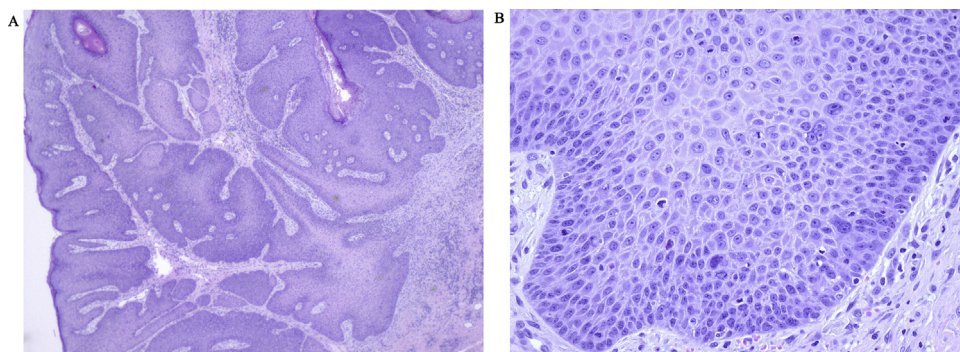

Fig. 2. a) H&E stained slide (magnification $\times 2.5$) of the verrucous carcinoma (primary excision). Epidermis is seen to the upper left. Explicit dyskeratotic changes are observed. b) H&E stained slide (magnification $\times 25$) of the verrucous carcinoma (primary excision). Note the several mitosis in proximity to the basal membrane.



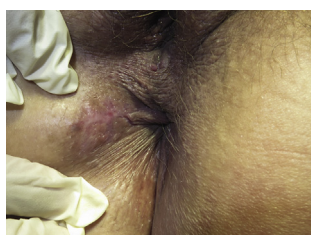

Fig. 1. The postoperative appearance of the excised verrucous carcinoma: A mobile 20×18 mm scar, located at 7–9 o'clock in the perianal area is observed.

patient was referred to a general surgeon in a private clinic, who had excised the tumor. Resection borders were not reported.

No bleeding, itching, painful sensations or previous history of lichen sclerosis were reported. The patient had no risk factors for HIV or symptoms from the gastrointestinal tract. The only medicine prescribed was peroral Imigrane for intermittent migraine. No lymphadenopathy was found.

The clinical presentation was a scar (a) of 20×18 mm located in close proximity to the anus remained from the primary excision (Fig. 1). A stalked, soft mobile tumor of 5×4 mm (b) was also observed in the perianal region at 4 o'clock (Fig. 2). Histopathologic evaluation of a 4 mm punch biopsy from lesion b determined that it was a benign fibroepithelial tumor. The patient was referred to the department of surgical gastroenterology, Herlev, Denmark, for endoscopy and further surgical intervention on the suspicion of involvement of the anal canal. PET-CT scan determined no signs of dissemination. A transrectal ultrasound examination revealed a tumour observed at 4 o'clock. This tumour involved the internal muscular sphincter of the anus and it was excised in toto. Histologic diagnosis was lichenoid inflammation.

Follow-up was set for 6 months in which the patient did not display any signs of relapse (Table 1).

3. Discussion

Verrucous carcinomas of the anogenital area are rare. They are low-grade variants of squamous cell cancer presenting as common genital warts [7]. Pathophysiological etiologies for anogenital verrucous carcinomas suspected are Human Papilloma Virus (HPV) type 6 and 11 [4]. Immunohistochemical staining showed no HPV in the excised tissue. The final histopathological diagnosis was VC. Tumour staging was ...

Differentiation between VC and BLT is clinically and histopathologically challenging. Zidar and colleagues recently suggested that anal verrucous carcinoma should be distinguished from BLT due to the lack of HPV [8]. This might also explain the lack of effect of local treatment by Podophyllotoxin to treat VC/BLT [8]. Some

pathologists equate BLT to verrucous carcinoma of the anogenital region [9], however, other authors classify VC as an intermediary lesion between condyloma acuminata and squamous cell carcinoma [10,11].

In this case, excision was done before admission to our department, which also sets limitations to the study. However, it is our belief that early recognition of VC is crucial in order to prevent late effects of such tumours. In larger VCs, endoscopy, Computed Tomography (CT) or Magnetic Resonance

Imaging (MRI) may locate extent of the lesion prior to surgical intervention. Rigorous excision with standard surgical margins and excision of subcutaneous fat is required as recurrence of verrucous carcinomas has a poor prognosis. Recurrence is not uncommon. Long term follow is thus suggested at 3–6 months interval due to the frequent transformation to usual type squamous carcinoma.

4. Conclusions

Clinicians should be aware of genital warts not responding to ordinary gold standard treatment and should consider tissue biopsies in these cases.

This work is reported in line with the SCARE criteria [12] and as well the PROCESS criteria [13].

Conflicts of interest

None declared.

Funding

No funding was received.

Ethical approval

The institution (Zealand University Hospital) exempts the case report from ethical approval.

Consent

Written consent from the patient was given prior to the data collection.

Author contribution

Hannah Trøstrup: study consent, design, data collection, interpretation, writing of the paper.

Steen H. Matzen: design, interpretation, writing of the paper.

Table 1

Clinical conclusions.

Management of verrucous carcinomas in the anogenital area:

Verrucous carcinomas of the anogenital area are rare, low-grade squamous cell cancers clinically resembling common genital warts
 Meticulous surgery including subcutaneous tissue should ensure free surgical margins
 Long term follow-up due to the propensity for recurrence
 Long term prognosis is good
 Clinicians should consider verrucous carcinoma in case of failure of local antimitotic Podophyllotoxin treatment of genital warts

Registration of research studies

Not applicable.

Guarantor

Steen H. Matzen.

Provenance and peer review

Not commissioned, externally peer reviewed.

Acknowledgement

The Department of Pathology, Zealand University Hospital, Roskilde, Denmark, who provided the H&E slides.

References

- [1] D.F. Dawson, J.K. Duckworth, H. Bernhard, Giant condyloma and verrucous carcinoma of the genital area, *Arch. Pathol.* 79 (1965) 225–231.
- [2] L.W. Lowenstein, Carcinoma-like condylomata acuminata of the penis, *Med. Clin. North Am.* 23 (1939) 789–795.
- [3] M. Nomikos, P. Barmapoutis, E. Papakonstantinou, Z. Chousiantis, P. Ouzounoglou, P. Efstathiadou, C. Katsifotis, A giant verrucous carcinoma of the penis presenting with a urinary sepsis and angina, *Case Rep. Med.* 2014 (2014) 207026.
- [4] R.A. Schwartz, Verrucous carcinoma of the skin and mucosa, *J. Am. Acad. Dermatol.* 32 (January (1)) (1995) 1–21.
- [5] M.R. Nasca, D. Innocenzi, G. Micali, Penile cancer among patients with genital lichen sclerosis, *J. Am. Acad. Dermatol.* 41 (December (6)) (1999) 911–914.
- [6] S.H. Wang, C.C. Chi, Y.W. Wong, A. Salim, S. Manek, F. Wojnarowska, *J. Eur. Acad. Dermatol. Venereol.* 24 (July (7)) (2010) 815–819.
- [7] E. Vandeweyer, F. Sales, R. Deraemacker, Cutaneous verrucous carcinoma, *Br. J. Plast. Surg.* 54 (March (2)) (2001) 168–170.
- [8] N. Zidar, C. Langner, K. Odar, L. Hosniak, K. Kamaradova, O. Daum, M.J. Pollheimer, P. Koserok, M. Poljak, Anal verrucous carcinoma is not related to infection with human papillomaviruses and should be distinguished from giant condyloma (Buschke–Löwenstein tumour), *Histopathology* 70 (May (6)) (2017) 938–945.
- [9] Lévy, C. Lebbe, Buschke–Löwenstein tumour: diagnosis and treatment, *Ann. Urol.* 40 (3) (2006) 175–178.
- [10] Creasman, et al., Malignant transformation of anorectal giant condyloma acuminatum (Buschke–Loewenstein tumor), in: *Diseases of the Colon & Rectum*, 1989.
- [11] W.V. Bogomoletz, F. Potet, G. Molas, Condylomata acuminata, giant condyloma acuminatum (Buschke–Loewenstein tumour) and verrucous squamous carcinoma of the perianal and anorectal region: a continuous precancerous spectrum? *Histopathology* 9 (November (11)) (1985) 1155–1169.
- [12] R.A. Agha, A.J. Fowler, A. Saetta, I. Barai, S. Rajmohan, D.P. Orgill, for the SCARE Group, The SCARE statement: consensus-based surgical case report guidelines, *Int. J. Surg.* 34 (2016) 180–186.
- [13] Riaz A. Agha, Alexander J. Fowler, Shivachan Rajmohan, Ishani Barai, Dennis P. Orgill, for the PROCESS Group, Preferred reporting of case series in surgery; the PROCESS guidelines, *Int. J. Surg.* 36 (Pt A) (2016) 319–323.

Open Access

This article is published Open Access at [sciencedirect.com](https://www.sciencedirect.com). It is distributed under the [IJSCR Supplemental terms and conditions](#), which permits unrestricted non commercial use, distribution, and reproduction in any medium, provided the original authors and source are credited.