



## **The Reliability of the Symax Method of Measuring the Radiographic Femoral Varus Angle**

Allpass, Maja; Miles, James Edward; Schmökel, Hugo

*Publication date:*  
2014

*Document version*  
Early version, also known as pre-print

*Citation for published version (APA):*  
Allpass, M., Miles, J. E., & Schmökel, H. (2014). *The Reliability of the Symax Method of Measuring the Radiographic Femoral Varus Angle*.





# The Reliability of the Symax Method of Measuring the Radiographic Femoral Varus Angle

<sup>1</sup>M. Allpass, <sup>1</sup>J. Miles, <sup>2</sup>H. Schmökel

<sup>1</sup>Department of Veterinary Clinical and Animal Sciences, DyrLægevej 16, 1870 Frederiksberg, Denmark

<sup>2</sup>Strömsholms Djursjukvård, Djursjukhusvägen 11, 734 94 Strömsholm, Sweden

## Conclusions & Perspectives

- When measuring the canine femoral varus angle (FVA) the Symax method presents satisfactory reliability in terms of repeatability.
- Curved femoral osteotomy presents good practicability and is successful in reducing the FVA in small breed dogs displaying more than 6° varus.
- Curved femoral osteotomy is potentially easier to perform than the wedge osteotomy in small breed dogs, and presents some advantages such as increased stability and adjustability.
- Next: 1) Comparison studies with other diagnostic modalities, such as CT and the influence of measuring method. 2) Further clinical evaluation of curved femoral osteotomies.

## Abstract

**Objective:** To determine the practicability of curved osteotomy to correct femoral varus in small breed dogs, and to assess the reliability of the Symax method of measuring the radiographic femoral varus angle (FVA).  
**Methods:** Eleven cadaveric femora plus one clinical case were included in this study. The FVA was measured using the Symax method on craniocaudal femoral radiographs. CORA principles were used to plan the curved osteotomy. Following osteotomy and planned correction of the FVA to 0°, the femur was stabilized with a 2.4 mm locking plate and screws (cadavers) or 2.0mm SOP plate (patient). FVA was reassessed from postoperative radiographs. All radiographs were blinded and randomized for statistical analysis. FVA measurement reliability was assessed using all radiographs (n=24), whereas surgical practicability was assessed from 8 femora with a preoperative FVA >6°.  
**Results:** Femoral varus measurements were repeatable (intraobserver repeatability coefficients of 1.9° [95% CI: 1.5°; 2.2°] and 2.1° [95% CI: 1.6°; 2.5°]) and reproducible (interobserver repeatability coefficient of 3.2° [95% CI: 3.0°; 3.3°]). Preoperative FVA for all femora was 8.4° (SD 3.0°). Preoperative FVA of specimens included in practicability testing was 9.8° (SD 2.7°). Postoperative FVA was significantly (P<.001) lower than preoperatively at 1.4° (SD 2.3°). In the clinical case, all symptoms of patellar luxation resolved and normal limb function returned the day after surgery. Osteotomy healing was uneventful.  
**Conclusion:** The Symax method for measuring FVA offers satisfactory repeatability and reproducibility. A curved osteotomy used according to CORA principles can practicably correct FVA in small breed dogs.  
**Clinical Relevance:** Curved osteotomy is potentially easier to perform on especially small breed dogs and presents other advantages over femoral wedge closing osteotomy procedures in correction of FVA, such as increased stability and adjustability. The femoral curved osteotomy in this study produced results comparable to wedge osteotomy and warrants further clinical evaluation.

## Introduction & Objectives

Distal femoral varus in the dog can predispose to medial patellar luxation. No gold-standard method has been established for measuring the canine FVA<sup>1</sup>. Differentiation between a normal FVA and pathologic varus is based on subjective recommendation rather than scientific fact. The Symax method of varus measurement has formerly been described in bone specimens<sup>2</sup>.

Surgical correction of femoral varus in a limited number of dogs has been reported using a closing wedge osteotomy<sup>3,4</sup>. In humans, curved osteotomy methods have proved superior to the wedge procedure in some aspects<sup>5</sup>.

### Hypotheses in this study:

- The Symax method provides satisfactory reliability (intra- and interobserver) when measuring the FVA.
- Curved femoral osteotomy performed according to the principles of center of rotation of angulation (CORA)<sup>5</sup> can significantly decrease a preoperative FVA of >6° in small breed dogs.



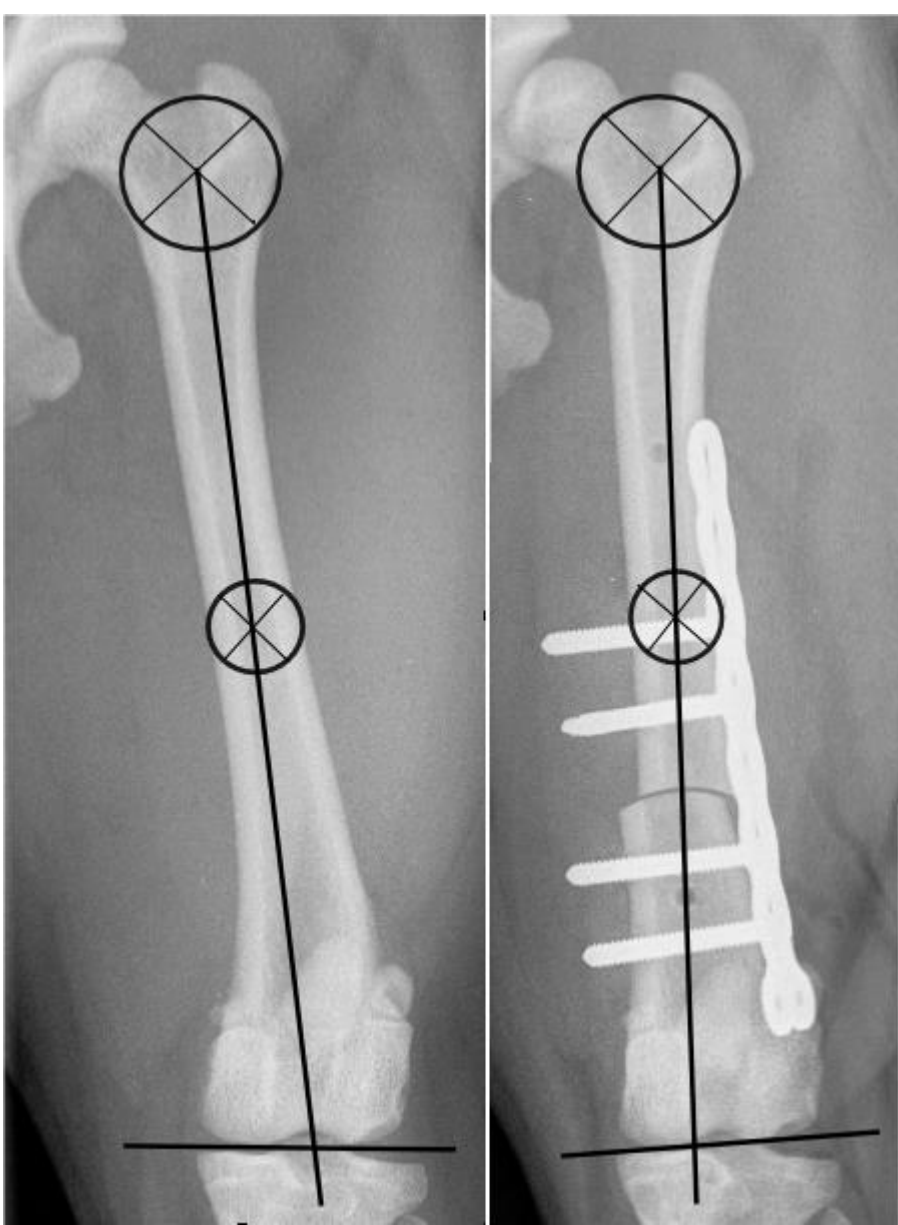

## Materials and Methods

A total of 12 femora (6 cadavers and one clinical case) from small breed dogs were included in this study. The procedure was as follows:

- FVA measured from radiographs using the Symax method
- Osteotomy planned and performed according to the CORA principles
- FVA reduced according to pre-surgical planning
- Osteotomy reduced and stabilized with a 2.4mm locking plate (Synthes)
- Post-surgical radiographs obtained to repeat FVA measurement.
- In the clinical case, a 2mm 6-hole SOP plate (Orthomed) was applied.

Pre- and post-surgical radiographs (n = 24) were included in the reliability testing<sup>6</sup> of the Symax method, after randomising and anonymising. Two observers measured the FVA in three separate readings.

For the statistical assessment of the curved osteotomy an inclusion criterion of > 6° (n = 8) was established. Significance of the reduction in the FVA from pre- to post-surgery radiographs was assessed using Student's t-test.



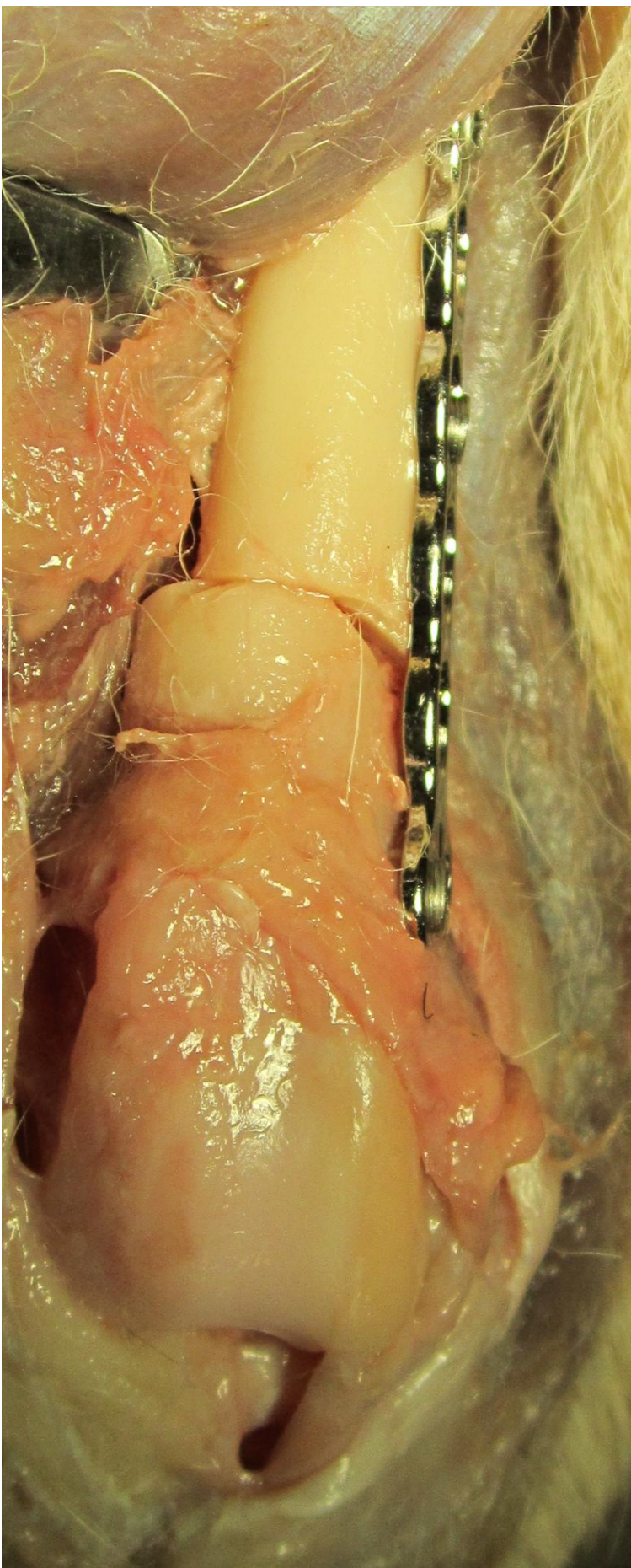

## Results

**Reliability:** Intra-observer within-subject standard deviation (wssd) was small (0.7°) indicating small variation between readings. Inter-observer wssd was also satisfactory (1.1°). Intra- and inter-observer repeatability coefficients were 1.9°-2.1° and 3.2° respectively.



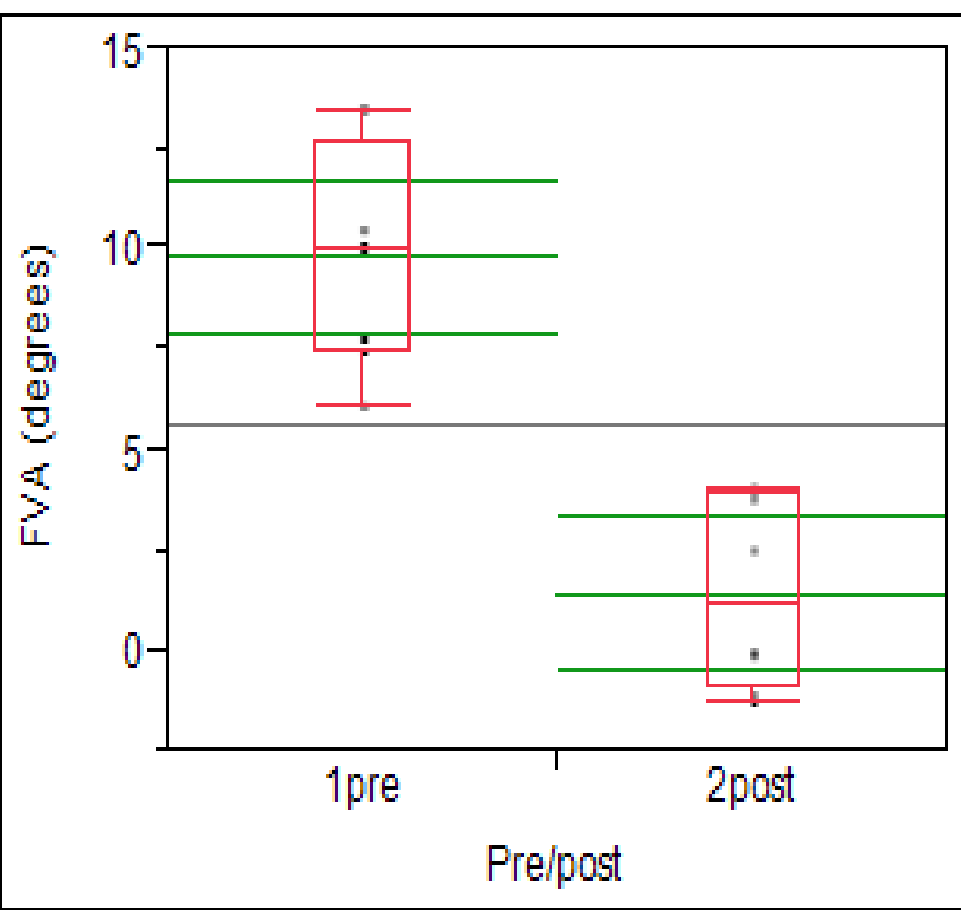

**Reduction in FVA:** The FVA in dogs with initial FVA > 6° (n = 8) was significantly (P=.05) reduced from 9.8° (SD 2.7°) to 1.4° (SD 2.3°).

## Literature cited

- Oxley B, Gemmill TJ, Pink J, et al. Precision of a Novel Computed Tomographic Method for Quantification of Femoral Varus in Dogs and an Assessment of the Effect of Femoral Malpositioning. *Veterinary Surgery* 2013; 42 (6): 751-758.
- Miles, JE, Svalastoga EL, Eriksen T (2013) Agreement and reliability of femoral varus measurements: a comparison of four techniques. *BSAVA abstract*.
- Swiderski JK and Palmer RH (2007). Long-term outcome of distal femoral osteotomy for treatment of combined distal femoral varus and medial patellar luxation: 12 cases (1999-2004). *J Am Vet Med Assoc* 231 (7): 1070-1075
- Roch SP and Gemmill TJ (2008). Treatment of medial patellar luxation by femoral closing wedge osteotomy using a distal femoral plate in four dogs. *J Small Anim Pract* 49 (3): 152-158.
- Paley D. Osteotomy concepts and frontal plane realignment. In: *Principles of deformity correction*. 1st ed. Berlin, Heidelberg: Springer-Verlag 2002; p. 99-154.
- Bland and Altman (1996) *Statistics notes: measurement error*. *BMJ* 313: 744

## Contact

Maja Allpass  
[maja\\_allpass@hotmail.com](mailto:maja_allpass@hotmail.com)  
University Hospital for Companion Animals  
DyrLægevej 16  
1870 Frb C  
Denmark