



PET imaging of urokinase-type plasminogen activator receptor (uPAR) in prostate cancer current status and future perspectives

Skovgaard, Dorthe; Persson, Morten; Kjaer, Andreas

Published in:
Clinical and Translational Imaging

DOI:
[10.1007/s40336-016-0197-4](https://doi.org/10.1007/s40336-016-0197-4)

Publication date:
2016

Document version
Publisher's PDF, also known as Version of record

Document license:
[CC BY](#)

Citation for published version (APA):
Skovgaard, D., Persson, M., & Kjaer, A. (2016). PET imaging of urokinase-type plasminogen activator receptor (uPAR) in prostate cancer: current status and future perspectives. *Clinical and Translational Imaging*, 4(6), 457-465. <https://doi.org/10.1007/s40336-016-0197-4>

PET imaging of urokinase-type plasminogen activator receptor (uPAR) in prostate cancer: current status and future perspectives

Dorthe Skovgaard¹ · Morten Persson² · Andreas Kjaer¹ 

Received: 24 May 2016 / Accepted: 25 June 2016 / Published online: 4 July 2016
© The Author(s) 2016. This article is published with open access at Springerlink.com

Abstract Overexpression of urokinase-type plasminogen activator receptors (uPAR) represents an important biomarker for aggressiveness in most common malignant diseases, including prostate cancer (PC). Accordingly, uPAR expression either assessed directly in malignant PC tissue or assessed directly in plasma (intact/cleaved forms)—provides independent additional clinical information to that contributed by PSA, Gleason score, and other relevant pathological and clinical parameters. In this respect, non-invasive molecular imaging by positron emission tomography (PET) offers a very attractive technology platform, which can provide the required quantitative information on the uPAR expression profile, without the need for invasive procedures and the risk of missing the target due to tumor heterogeneity. These observations support non-invasive PET imaging of uPAR in PC as a clinically relevant diagnostic and prognostic imaging method. In this review, we will focus on the recent development of uPAR PET and the relevance within prostate cancer imaging. Novel antibody and small-molecule radiotracers-targeting uPAR, including a series of uPAR-targeting PET ligands, based on the high affinity peptide ligand AE105, have been synthesized and tested in vitro and in vivo in preclinical murine xenograft models

and, recently, in a first-ever clinical uPAR PET study in cancer patients, including patients with PC. In this phase I study, a high and specific uptake of the tracer ⁶⁴Cu-DOTA-AE105 was found in both primary tumors and lymph node metastases. The results are encouraging and support large-scale clinical trials to determine the utility of uPAR PET in the management of patients with PC with the goal of improving outcome.

Keywords uPAR · PET · Prostate cancer · Radionuclide imaging · Theranostics · Molecular imaging

Introduction

Prostate cancer (PC) is the most commonly diagnosed cancer amongst men in western countries [1]. The prognosis of PC is highly variable, with some PCs remaining latent disease not causing any clinical symptoms or morbidity, whereas other PCs are aggressive and associated with fast progression and high mortality [1, 2]. Due to limitations of the currently available diagnostic and prognostic tools, over-diagnosis and unnecessary treatment of indolent disease are a major issue, and novel diagnostic and/or prognostic biomarkers for PC are urgently needed [1, 3].

New sophisticated molecular imaging modalities with multiparametric magnetic resonance imaging (mpMRI) and positron emission tomography (PET) using ¹⁸F-fluoro-deoxy-glucose (FDG), radiolabeled choline, and alternative radioligands, such as gastrin-releasing peptide receptor (GRPR)-targeting ligand and prostate-specific membrane antigen (PSMA)-targeting ligand, are currently investigated for all aspects of PC, including diagnosis and localization, staging, active surveillance, prognosis, and monitoring recurrence [1].

D. Skovgaard, M. Persson, and A. Kjaer authors contributed equally to this work.

✉ Andreas Kjaer
akjaer@sund.ku.dk

¹ Department of Clinical Physiology, Nuclear Medicine & PET and Cluster for Molecular Imaging, Rigshospitalet and University of Copenhagen, National University Hospital, Blegdamsvej 9, 2100 Copenhagen, Denmark

² Curasight, Copenhagen, Denmark

In this review, we will focus on PET imaging of a new promising molecular target; urokinase-type plasminogen activator receptor (uPAR) in PC as a clinically relevant diagnostic and prognostic imaging biomarker with the possibility of distinguishing indolent tumors from the invasive phenotype. The majority of references for this review were found by searching PubMed for “uPAR”, “urokinase-type plasminogen activator receptor”, “prostate cancer”, and ‘PET’ or ‘positron emission tomography’. Additional references were also incorporated on the basis of the author’s experience in basic research within uPAR or related fields as well as by cross-referencing.

uPAR and the aggressive phenotype

The urokinase plasminogen activator (PA) system plays a key role in the pericellular proteolytic activity which is required for tissue remodeling during normal physiological

conditions, such as wound healing and initiation of angiogenesis, but also in pathophysiological processes, such as cancer invasion [2–7] (Fig. 1). The PA system consists of the serine protease urokinase-type plasminogen (uPA), its glycosylphosphatidylinositol (GPI)-anchored cell membrane receptor (uPAR), and two specific inhibitors PAI-1 and PAI-2. uPA binds with high affinity to uPAR and, consequently, converts plasminogen to active plasmin, which activates several proteases related to the degradation of extracellular matrix proteins and basal membranes, thereby facilitating cancer cell invasion and metastasis [8]. It has become increasingly clear that PA not only is central in proteolytic degradation of extracellular matrix but also affects multiple other aspects of the tumor progression and development by eliciting tumor-associated processes, such as cell proliferation, cell adhesion and migration, chemotaxis, and cell survival through interactions with co-receptors to relay intracellular downstream signaling pathways. Integrins, G-protein-coupled receptors, and

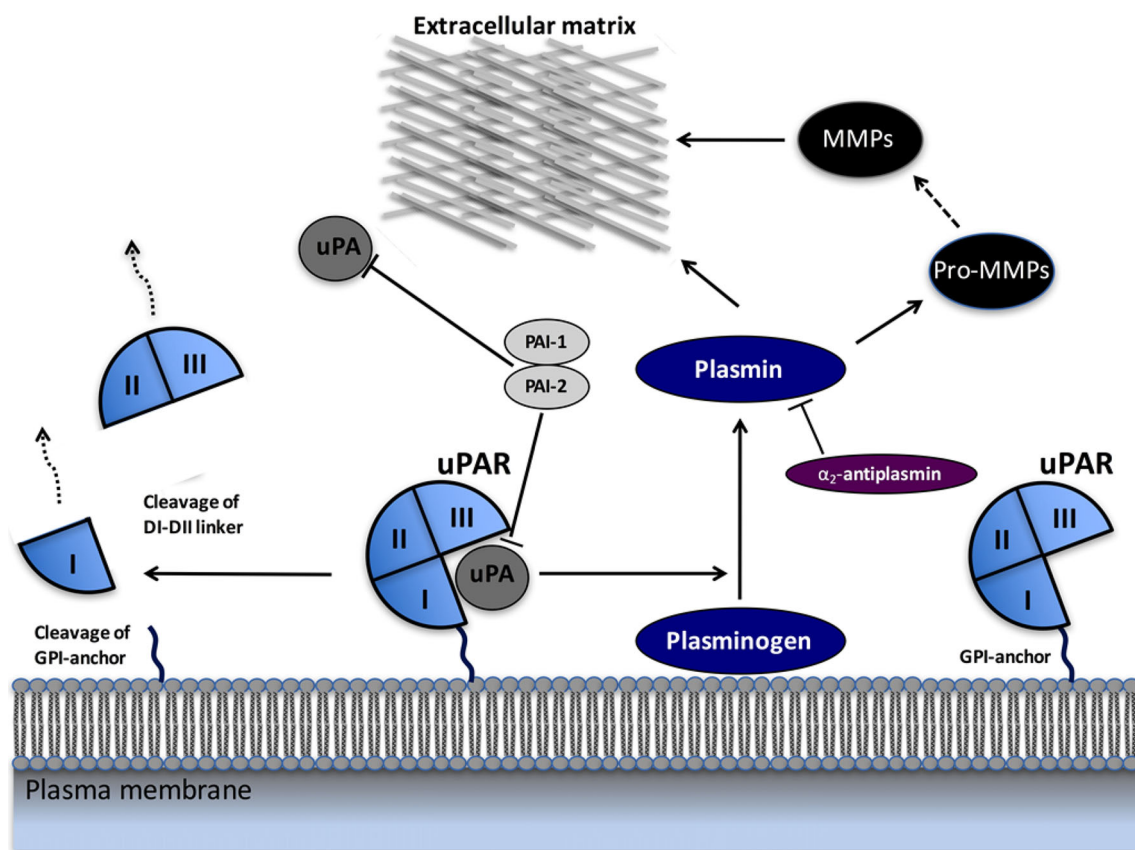

Fig. 1 Schematic overview of the uPA/uPAR system. Urokinase-type plasminogen activator receptor (uPAR) is tethered to the cell membrane with a glycosylphosphatidylinositol (GPI) anchor and binds the protease urokinase-type plasminogen activator (uPA). uPA cleaves plasminogen, generating the active protease plasmin. Plasmin cleaves and activates matrix metalloproteinases (MMPs). Both plasmin and MMPs degrade many extracellular matrix (ECM) components

and thereby promote cancer invasion and metastasis. The proteolytic activities of uPA and plasmin are inhibited by PAI1, PAI2, and α2-antiplasmin. When uPA is bound to uPAR, there is cleavage between the GPI-anchor and the uPAR, releasing suPAR into the vascular system, and uPA also cleaves uPAR in the linker between its first and second domains (D1 and D2), generating a soluble D1 fragment and a membrane-associated D2–D3 fragment

growth factor receptors are found to directly interact with uPAR, and are assumed to serve as co-receptors for uPAR-mediated PAR-mediated downstream signaling and/or activation pathways [9].

Using various biochemical assays; immunohistochemistry (IHC), tissue micro-arrays, and reverse transcriptase-polymerase chain reactions (PCR), uPAR expression can be assessed directly in tumor specimens and is particularly high in cancer cells at the very front of the invasive tumor as well as in tumor-associated stromal cells, such as fibroblasts and macrophages [10–12]. High-tumor expression of uPAR has shown to predict adverse outcome in a wide variety of malignancies, including breast, colorectal, pancreatic, and PC [5].

In addition, uPAR can be cleaved from the membrane, and high levels of soluble uPAR and/or various uPAR forms in the blood have been reported in a number of cancers. Intact uPAR(I–III) can be cleaved by uPA, releasing domain I [uPAR(I)], while leaving uPAR(II–III) on the cell surface. Both of the glycolipid-anchored uPAR forms [uPAR(II–III) and uPAR(I–III)] can be shed from the cell membrane, resulting in three soluble uPAR forms [uPAR(I–III) and uPAR(II–III) as well as uPAR(I)] detectable in the blood [13]. Interestingly, the cleaved soluble uPAR forms have been demonstrated to be independent prognostic markers in various types of cancer [14], such as colorectal [15, 16], breast [17], lung [18], and PC [19]. However, measurement of plasma levels of uPAR (intact/cleaved domains) will always only be an indirect indicator for the expression level in the tumor. Moreover, the lack of correlation between tumor tissue uPAR expression and the level of secreted different forms of uPAR [20], together with the fact, the majority of cancer patients have uPAR levels within the reference interval of healthy individuals [21], further complicate the information achievable. This is, perhaps, the main reason for the lack of routine clinical use of plasma uPAR measurements. It seems that localized measurements, encompassing the heterogeneity, in the tumor and in the local microenvironment, are necessary for optimal uPAR-based diagnostic and prognostic information.

uPAR and prostate cancer

Compared to other malignant diseases, such as breast cancer and colorectal cancer, the role of uPAR expression in PC is less well investigated and the majority of studies are based on relatively small patient populations (<200 patients) focusing on blood levels of either intact or cleaved forms of uPAR. Indeed, only few studies have attempted to measure expression of uPAR directly in prostate tumor specimens using the established biochemical techniques.

In general, uPAR IHC on PC tissue (biopsies or surgical specimens) has demonstrated increased uPAR expression in PC [22–25]. Examples of such studies include the use of standard IHC on tissue micro-arrays, where Cozzi et al. [25] found uPAR overexpression in primary PC cells, surrounding tumor-associated stromal cells and lymph node metastases, but not in normal prostate tissue. uPAR expression was highly related to disease progression and tumor differentiation, including Gleason score. An association between high uPAR detected by IHC and relevant pathological and clinical parameters, such as high Gleason score, advanced tumor stage, positive lymph node status, and incomplete tumor resection has also been confirmed in other studies [24, 26]. However, in the study by Cozzi et al. [25] and in a more recent study by Gupta et al. [26], no difference in biochemical free survival was demonstrated, possibly explained by short follow-up with only few patients experiencing biochemical progression. Importantly, others have successfully found significant impact of uPAR valuated by IHC staining of tumor specimens, on the prognosis of PC patients [24].

Similar to the immunohistochemical analysis, uPAR expression at mRNA level has only been investigated in a limited number of studies and only in small populations of PC patients, using either *in situ* hybridization or real-time quantitative PCR (qPCR) [22, 23, 27, 28]. Riddick et al. [28] used qPCR and found increased mRNA expression in malignant tissue samples from patients with PC compared to non-malignant samples from patients with benign prostatic hyperplasia with statistically significant positive correlations with Gleason score. However, this could not be confirmed in the study by Al-Jabani et al. [27], where increased mRNA expression levels of uPA and PAI-1 and not uPAR were found in PC tissue compared to benign prostate hyperplasia and normal prostate tissue.

As already mentioned, the majority of studies investigating implications of uPAR in PC diagnosis and prognosis have focused on the assessment of circulating soluble uPAR. In line with this, serum from patients with PC contains elevated levels of soluble uPAR compared with patients with benign prostatic hypertrophy and healthy controls [29]. In addition, pre-operative circulating total uPAR levels were found to be higher among patients with higher biopsy Gleason grade, extraprostatic extension, and lymph node positive disease after radical prostatectomy, and, indeed, PC patients with bone metastasis exhibited significantly higher uPAR levels compared with patients with localized disease or patients with lymph node metastasis [30]. Furthermore, studies have found significantly lowered overall survival rate of PC patients with high plasma levels of uPAR compared with low serum uPAR levels [27, 29]. In the most recently published study, the plasma levels of the cleaved uPAR forms, uPAR(I–III) + uPAR(II–III) and

uPAR(I) levels, were significantly higher, while level of intact uPAR(I–III) did not differ, in hormone-naïve and castrate-resistant patients compared with patients with localized disease, highlighting that analysis of the cleaved forms might be superior and, thus, provide additional prognostic and predictive information [31].

Although no definite conclusion can be drawn, the majority of studies, although based on relatively small populations, find uPAR expression, either assessed directly in the malignant PC tissue or in plasma (intact/cleaved forms), to be a largely independent analytical variable, conceivably offering clinical information that is different from and additive to that contributed by PSA, Gleason score, and other relevant pathological/clinical parameters. These observations highlight and support that non-invasive imaging of uPAR in PC, with the possibility of distinguishing indolent tumors from the invasive phenotype, could become a clinically relevant diagnostic and prognostic imaging biomarker, as also identified by different authors [6, 32].

uPAR PET imaging

One of the major challenges when assessing uPAR expression directly in tumor specimen is intra-tumor heterogeneity. This is of special importance in PC, which is recognized as often being multifocal disease with a broad spectrum of clinical, pathologic, and molecular characteristics, emphasized by the routinely used 12-core biopsy protocol for diagnosis of PC [33]. In this respect, non-invasive molecular imaging by PET offers a very attractive technology platform, which can provide the required information on the global expression profile or function of the target, such as uPAR, without the need for invasive procedures [3] and the risk of missing the target due to tumor heterogeneity.

Detailed insight into the molecular basis underlying the interactions between uPAR and its ligand uPA has been obtained by X-ray crystallography and surface plasmon resonance studies. Importantly, these structural studies also defined possible target sites in uPAR for small molecules, which have led the development of a series of small peptides applicable for non-invasive molecular imaging of uPAR expression in vivo by positron emission tomography [34].

In a uPAR PET proof-of-concept study [35], one of these peptides, AE105 [36], conjugated with the metal chelator DOTA in the N-terminal and labeled with ^{64}Cu was used. MicroPET imaging of mice-bearing uPAR-positive U87MG human glioblastoma and uPAR-negative MDA-MB-435 human breast cancer xenografts was used to illustrate the ability to specifically detect human uPAR. A

high accumulation in the uPAR-positive U87MG xenograft tumor (10.8 ± 1.5 % ID per g) compared with the uPAR-negative MDA-MB-435 xenograft tumor (1.2 ± 0.6 % ID per g) was found 4.5 h after injection. The specificity of the tracer was further validated by comparing the uptake of a non-binding variant of the peptide in the uPAR-positive U87MG xenograft and by performing a blocking experiment using excessive pre-dose of non-labeled peptide resulting in reduced tumor uptake, thus illustrating the specificity of ^{64}Cu -DOTA-AE105 for non-invasive PET imaging of uPAR [35].

In our group, the focus has also been on AE105 in our efforts to develop a uPAR-targeting PET ligand. We have investigated the use of different metal-binding chelators and different isotopes, including ^{64}Cu , ^{68}Ga , and ^{18}F [4, 37–40] (Fig. 2). Importantly, in our first experience, we found a significant correlation between tumor uptake of ^{64}Cu -DOTA-AE105 on microPET images of human tumor xenografts and uPAR expression level in the tumor tissue [37]. However, our results also revealed a relatively high accumulation of ^{64}Cu in the liver, a known site for ^{64}Cu accumulation, and a well-established indirect marker of instability of ^{64}Cu -based ligands in rodents [41, 42]. Therefore, two improved metal chelators (^{64}Cu -CB-TE2A-AE105 and ^{64}Cu -CB-TE2A-PA-AE105) based on cross-bridge cyclam N-conjugated to the AE105 were developed and tested both in vitro and in vivo in preclinical mice cancer models. In particular, ^{64}Cu -CB-TE2A-PA-AE105 exhibited an improved tumor-to-liver ratio. In line with this and based on the fast tumor uptake observed in our study, we hypothesized that the use of ^{68}Ga instead of ^{64}Cu could maintain tumor uptake and reduce the non-specific uptake in non-target tissue, especially the liver. Furthermore, the half-life of ^{68}Ga more resembles the biological half-life of our peptide-based ligand, and as ^{68}Ga is a generator-based radionuclide, this could make our ligand more widely used in PET centers. The results of using ^{68}Ga showed a significant reduction in liver uptake as expected for both ^{68}Ga -DOTA-AE105 and ^{68}Ga -NODAGA-AE105 [38]. However, this reduction was also accompanied by a reduction in tumor uptake and a lower tumor-to-kidney ratio, compared with ^{64}Cu -DOTA-AE105. Later, we tested ^{18}F -labeled uPAR PET ligand, ^{18}F -AIF-NOTA-AE105, and effectively visualized non-invasively uPAR-positive PC in mice models with high tumor-to-background ratio. Ex vivo uPAR expression analysis on extracted tumors confirmed human uPAR expression that correlated close with tumor uptake of ^{18}F -AIF-NOTA-AE105. In our latest effort to develop a clinical uPAR PET ligand, ^{64}Cu -NOTA-AE105 and ^{68}Ga -NOTA-AE105 were developed and investigated in a human orthotopic glioblastoma model in mice [40]. Again, uPAR expression levels correlated with uPAR radiotracer uptake in resected glioblastoma tumors.

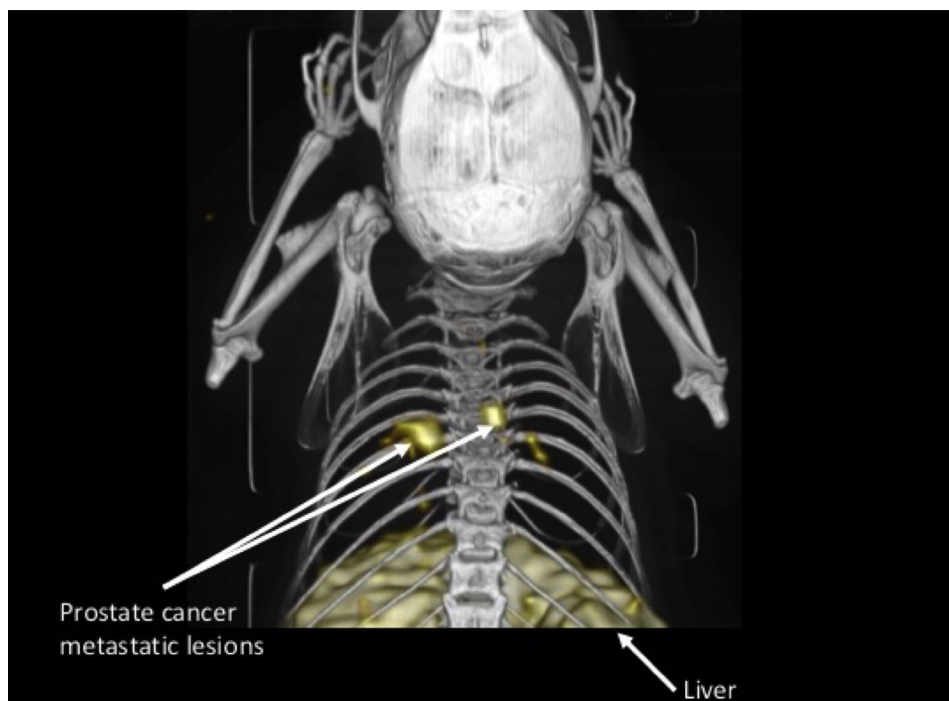

Fig. 2 uPAR PET imaging of small metastatic lesions. In a mouse model of disseminated human prostate cancer and in this mouse model of disseminated prostate cancer, C-3 M-LUC2 cells are inoculated by intracardiac injection to mimic intravascular dissemination and subsequent systemic establishment of metastatic disease. As the PC-3 M-LUC2 cell-line is stably transfected with luciferase, the formation of small metastatic lesions can be followed with

bioluminescence imaging (BLI). By comparison all tumors, lesions identified on BLI scanning were also identified on uPAR PET on day 31 post initiation. *Arrows* indicate metastatic lesions with clearly visualized uptake of ^{64}Cu -DOTA-AE105 and unspecific uptake of ^{64}Cu in the liver Adapted with permission from [48]. Copyright 2014 American Chemical Society

uPAR PET imaging in patients with PC

As the first step towards clinical translation of uPAR PET imaging, we have conducted and reported the first-in-humans trial of ^{64}Cu -DOTA-AE105 (ClinicalTrials.gov: NCT02139371). By definition, the primary endpoints of a phase I clinical study are safety, biodistribution, and dosimetry assessment based on three successive PET scans performed at 1, 3, and 24 h post injection. We included total of ten patients with urinary bladder (three patients), breast (three patients), and prostate cancer (four patients). Importantly, no adverse events or clinically detectable pharmacologic effects were found. Radiation dosimetry analysis estimated an effective dose of 0.0276 mSv/MBq, closely resembling the predicted effective dose from our previous mouse study [43], and equaling 5.5 mSv for a 200 MBq dose, which is lower/comparable radiation dose to the dose received from a standard FDG-PET [44]. Secondary objectives were to investigate the uptake in primary tumor lesions and potential metastases. Four patients with newly diagnosed and biopsy-proven PC (mean age 68, Gleason score 7–9) were uPAR PET scanned prior to surgical pelvic lymphadenectomy for staging and prostatectomy if indicated.

In all four patients, a high and specific uptake in the primary intraprostatic lesion was found (Fig. 3). Histopathological examination of three available surgical specimens confirmed a general pattern of uPAR expression in the primary tumor, supporting target-specific uptake of ^{64}Cu -DOTA-AE105. One patient had several visible uPAR PET positive lymph nodes in the pelvic region, which was confirmed during the staging operation and the following histopathological assessment confirmed prostate adenocarcinoma in three out of six removed lymph nodes (Fig. 3). Two patients had no signs of metastases on neither uPAR PET nor perioperative staging, while the last patient was found to have a metastasis in 1 out of 17 regional lymph nodes that were not visualized on uPAR PET or CT. The results of this phase I study was encouraging with uPAR PET being able to identify both primary tumors and lymph node metastases in PC, although the limited number of patients precludes an evaluation of uPAR PET in the initial staging of PC. We have recently conducted another new phase I study, where safety, pharmacokinetics and dosimetry of a ^{68}Ga -labeled version of AE105 (^{68}Ga -NOTA-AE105) are being investigated in cancer patients (ClinicalTrials.gov: NCT02437539), and data are currently under evaluation.

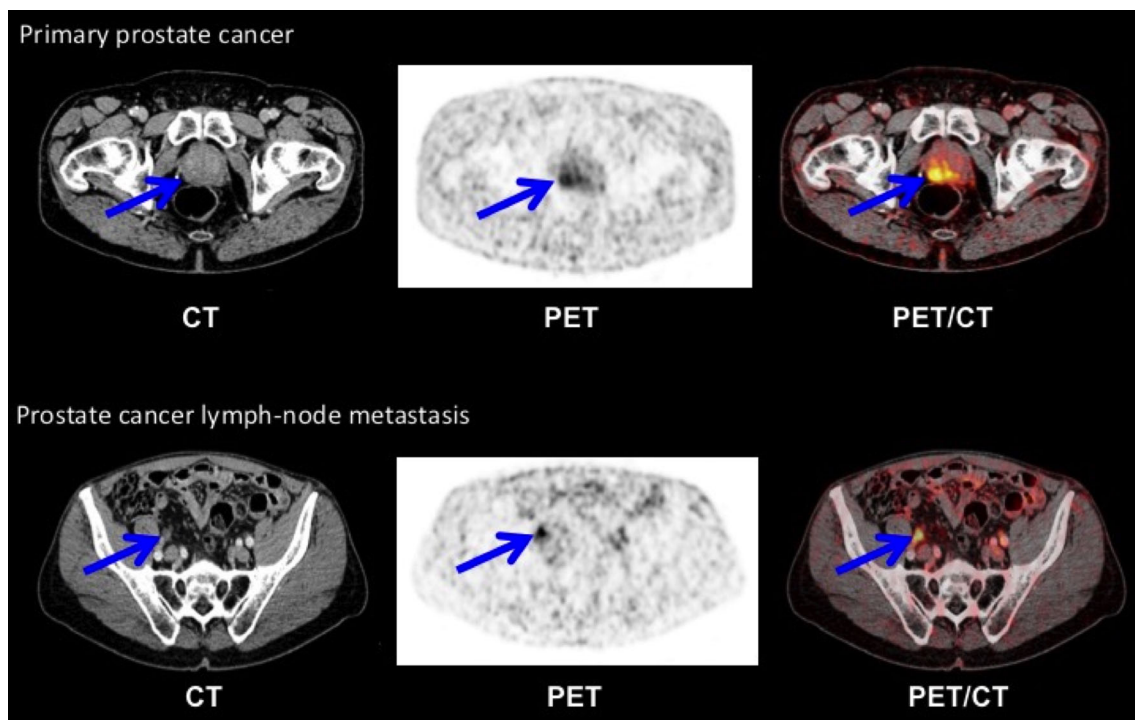

Fig. 3 uPAR PET imaging of patients with newly diagnosed prostate cancer. Representative transverse CT, PET, and co-registered PET/CT images from the first-ever uPAR PET study in humans. *Upper panel* shows a primary tumor lesion (blue arrow) with high uptake of ^{64}Cu -DOTA-AE105. uPAR immunohistochemistry on surgically removed prostate cancer tissue confirmed general pattern of uPAR

expression. *Bottom* images show a uPAR-positive regional lymph node metastasis (blue arrow) with high ^{64}Cu -DOTA-AE105 uptake. The subsequent staging operation and histopathological assessment confirmed prostate adenocarcinoma in three out of six removed lymph nodes. Reproduced from [44] with permission

Future directions

PET imaging of uPAR expression seems to be highly promising and several important clinical questions in both primary and metastatic PC can potentially be addressed using uPAR PET.

In the diagnostic work up of patients suspected of PC, various imaging techniques have been suggested to enhance detection and localization of intraprostatic tumors [1]. The current guideline with transrectal/perineal core needle biopsies has a false negative rate of 20–25 % [45], and it is suggested that the use of specific molecular imaging might be helpful in image-guided biopsies, especially in patients with the previous negative findings [46]. However, since overtreatment is a big issue in localized PC, a huge clinical potential lies in the possibility of distinguishing indolent tumors from the invasive phenotype [44]. As noted above, uPAR expression correlates with PC aggressiveness. As such, it could be expected that with a quantitative imaging modality, such as PET, the degree of radiotracer uptake might correlate with pathological and clinical parameters, e.g., Gleason score and prognosis. Clinically, significant disease that would benefit from aggressive therapy with prostatectomy or radiotherapy

instead of watchful-waiting could potentially be non-invasively identified by uPAR PET imaging.

Another important clinical implication of uPAR PET is pre-operative staging. The ability of uPAR PET to pre-operatively identify pelvic lymph node involvement in high-risk primary PC will have to be investigated in well-designed prospective studies. In addition, uPAR PET can be applied in the context of biochemical recurrence following failed local therapy (usually detected as a rise in serum PSA level). In these patients, a sensitive and reliable imaging assessment for the localization of the site of recurrent disease would potentially provide more appropriate guidance of treatment. Especially, in this indication, it will be relevant to perform a head-to-head comparison with the PSMA-targeting ligands that, in the recent years, have found widespread use in biochemical recurrence due to higher sensitivity than any other modality for relapse localization.

In addition, targeting of uPAR with a monoclonal antibody blocking the biologic functions of uPAR was, recently, shown to have a potent and encouraging therapeutic effect in murine prostate cancer models, including bone metastases formation [47]. A non-invasive method for specific assessment of tumor uPAR expression status

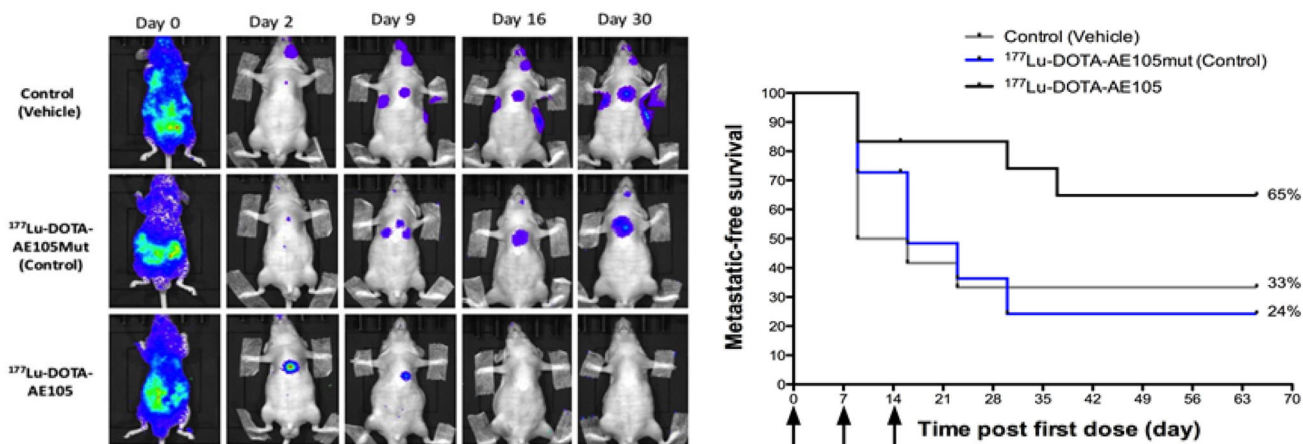

Fig. 4 uPAR-targeted radionuclide therapy with ^{177}Lu -DOTA-AE105 inhibits dissemination of metastatic prostate cancer. In a mouse model of disseminated prostate cancer (the same study as Fig. 2), the formation of small metastatic lesions was followed with bioluminescence imaging (BLI). The study investigated three groups (1, vehicle-treated controls; 2, control group treated with ^{177}Lu -labeled non-binding control peptide; 3, treatment group receiving ^{177}Lu -DOTA-A50150). Representative bioluminescence imaging for

each of three treatment group during the 30 day-study depicts a clear tendency for an increased metastatic burden in both control groups (vehicle and ^{177}Lu -DOTA-AE105mut) compared with the uPAR-targeted treatment group (^{177}Lu -DOTA-AE105). A Kaplan–Meier plot shows the metastatic-free survival in each of the three treatment groups. Adapted with permission from [48]. Copyright 2014 American Chemical Society

would be valuable. Such a tool would be clinically relevant for the guidance of patient management and as companion diagnostics for emerging uPAR-targeting therapies.

An innovative and interesting perspective is to combine non-invasive PET imaging and targeted radionuclide therapy in the management of metastatic PC. In this setting, the same targeting ligand is radiolabeled with either a positron-emitting nuclide for PET imaging or an alpha/beta-emitter nuclide for therapeutic intervention. Such a dual functionality aligns excellently with the concept of personalized medicine [48]. Targeted radiotherapy has shown promising results in several cancers, with somatostatin receptor-based targeting of neuroendocrine tumors being the most successful so far [49], but also recently applied in PC with ^{223}Ra (ZofigoTM), an alpha-emitter, for treatment of bone-related pain in castration-resistant PC with bone metastases [50]. In fact, we have conducted two preclinical proof-of-concept studies with DOTA-AE105 conjugated with the beta-emitter ^{177}Lu for uPAR-targeted radionuclide therapy in colorectal cancer [51] and in metastatic PC [48]. In metastatic PC (Fig. 4), we found a significant reduction in metastatic lesions and longer overall metastatic-free survival in mice treated with ^{177}Lu -DOTA-AE105 compared to controls, thus setting the stage for a uPAR-mediated theranostic approach [48].

Conclusion

Due to the importance in cancer invasion and metastatic development, uPAR is an attractive molecular target for non-invasive PET imaging in PC with the possibility of

becoming a clinically relevant diagnostic and prognostic imaging biomarker. Several versions of uPAR-targeting PET ligands based on the high affinity peptide ligand AE105 have been synthesized and tested preclinically in human xenograft mouse models and, recently, also in a first-ever clinical uPAR PET study in humans that included also patients with PC. The clinical results, so far, are limited, but encouraging and support large-scale clinical trials to determine the utility of uPAR PET in the management of patients with PC with the goal of improving outcome.

Compliance with ethical standards

AK and MP are inventors of the composition of matter of uPAR PET with a filed patent application: Positron-Emitting Radionuclides Labeled Peptides for Human uPAR PET Imaging (WO 2014/086364 A1). MP and AK are co-founders of a start-up company (Curasight) that has licensed the uPAR PET patent to commercialize the uPAR PET technology. DS has received financial research support from Curasight.

As a review, this article does not report original human or animal studies.

Open Access This article is distributed under the terms of the Creative Commons Attribution 4.0 International License (<http://creativecommons.org/licenses/by/4.0/>), which permits unrestricted use, distribution, and reproduction in any medium, provided you give appropriate credit to the original author(s) and the source, provide a link to the Creative Commons license, and indicate if changes were made.

References

1. Evangelista L, Briganti A, Fanti S, Joniau S, Reske S, Schiavina R, Stief C, Thalmann GN, Picchio M (2016) New clinical

- indications for F/C-choline, new tracers for positron emission tomography and a promising hybrid device for prostate cancer staging: a systematic review of the literature. *Eur Urol*. doi:[10.1016/j.eururo.2016.01.029](https://doi.org/10.1016/j.eururo.2016.01.029)
2. Almasi CE, Brasso K, Iversen P, Pappot H, Hoyer-Hansen G, Dano K, Christensen IJ (2011) Prognostic and predictive value of intact and cleaved forms of the urokinase plasminogen activator receptor in metastatic prostate cancer. *Prostate* 71(8):899–907. doi:[10.1002/pros.21306](https://doi.org/10.1002/pros.21306)
 3. Persson M, Kjaer A (2013) Urokinase-type plasminogen activator receptor (uPAR) as a promising new imaging target: potential clinical applications. *Clin Physiol Funct Imaging* 33(5):329–337. doi:[10.1111/cpf.12037](https://doi.org/10.1111/cpf.12037)
 4. Persson M, Liu H, Madsen J, Cheng Z, Kjaer A (2013) First (18)F-labeled ligand for PET imaging of uPAR: in vivo studies in human prostate cancer xenografts. *Nucl Med Biol* 40(5):618–624. doi:[10.1016/j.nucmedbio.2013.03.001](https://doi.org/10.1016/j.nucmedbio.2013.03.001)
 5. Duffy MJ (2004) The urokinase plasminogen activator system: role in malignancy. *Curr Pharm Des* 10(1):39–49
 6. Boonstra MC, Verspaget HW, Ganesh S, Kubben FJ, Vahrmeijer AL, van de Velde CJ, Kuppen PJ, Quax PH, Sier CF (2011) Clinical applications of the urokinase receptor (uPAR) for cancer patients. *Curr Pharm Des* 17(19):1890–1910
 7. Ploug M, Behrendt N, Lober D, Dano K (1991) Protein structure and membrane anchorage of the cellular receptor for urokinase-type plasminogen activator. *Semin Thromb Hemost* 17(3):183–193. doi:[10.1055/s-2007-1002608](https://doi.org/10.1055/s-2007-1002608)
 8. Dano K, Behrendt N, Hoyer-Hansen G, Johnsen M, Lund LR, Ploug M, Romer J (2005) Plasminogen activation and cancer. *Thromb Haemost* 93(4):676–681. doi:[10.1267/THRO05040676](https://doi.org/10.1267/THRO05040676)
 9. Noh H, Hong S, Huang S (2013) Role of urokinase receptor in tumor progression and development. *Theranostics* 3(7):487–495. doi:[10.7150/thno.4218](https://doi.org/10.7150/thno.4218)
 10. Mekki AH, Pourgholami MH, Morris DL (2014) Involvement of urokinase-type plasminogen activator system in cancer: an overview. *Med Res Rev* 34(5):918–956. doi:[10.1002/med.21308](https://doi.org/10.1002/med.21308)
 11. Jacobsen B, Ploug M (2008) The urokinase receptor and its structural homologue C4.4A in human cancer: expression, prognosis and pharmacological inhibition. *Curr Med Chem* 15(25):2559–2573
 12. Alpizar-Alpizar W, Christensen IJ, Santoni-Rugiu E, Skarstein A, Ovrebo K, Illemann M, Laerum OD (2012) Urokinase plasminogen activator receptor on invasive cancer cells: a prognostic factor in distal gastric adenocarcinoma. *Int J Cancer* 131(4):E329–E336. doi:[10.1002/ijc.26417](https://doi.org/10.1002/ijc.26417)
 13. Hoyer-Hansen G, Ronne E, Solberg H, Behrendt N, Ploug M, Lund LR, Ellis V, Dano K (1992) Urokinase plasminogen activator cleaves its cell surface receptor releasing the ligand-binding domain. *J Biol Chem* 267(25):18224–18229
 14. Rasch MG, Lund IK, Almasi CE, Hoyer-Hansen G (2008) Intact and cleaved uPAR forms: diagnostic and prognostic value in cancer. *Front Biosci* 13:6752–6762
 15. Ganesh S, Sier CF, Heerding MM, Griffioen G, Lamers CB, Verspaget HW (1994) Urokinase receptor and colorectal cancer survival. *Lancet* 344(8919):401–402
 16. Stephens RW, Nielsen HJ, Christensen IJ, Thorlacius-Ussing O, Sorensen S, Dano K, Brunner N (1999) Plasma urokinase receptor levels in patients with colorectal cancer: relationship to prognosis. *J Natl Cancer Inst* 91(10):869–874
 17. Riisbro R, Christensen IJ, Piironen T, Greenall M, Larsen B, Stephens RW, Han C, Hoyer-Hansen G, Smith K, Brunner N, Harris AL (2002) Prognostic significance of soluble urokinase plasminogen activator receptor in serum and cytosol of tumor tissue from patients with primary breast cancer. *Clin Cancer Res* 8(5):1132–1141
 18. Almasi CE, Drivsholm L, Pappot H, Hoyer-Hansen G, Christensen IJ (2013) The liberated domain I of urokinase plasminogen activator receptor—a new tumour marker in small cell lung cancer. *APMIS* 121(3):189–196. doi:[10.1111/j.1600-0463.2012.02955.x](https://doi.org/10.1111/j.1600-0463.2012.02955.x)
 19. Kjellman A, Akre O, Gustafsson O, Hoyer-Hansen G, Lilja H, Norming U, Piironen T, Tornblom M (2011) Soluble urokinase plasminogen activator receptor as a prognostic marker in men participating in prostate cancer screening. *J Intern Med* 269(3):299–305. doi:[10.1111/j.1365-2796.2010.02284.x](https://doi.org/10.1111/j.1365-2796.2010.02284.x)
 20. de Witte JH, Foekens JA, Brunner N, Heuvel JJ, van Tienoven T, Look MP, Klijn JG, Geurts-Moespot A, Grebenchtchikov N, Benraad T, Sweep CG (2001) Prognostic impact of urokinase-type plasminogen activator receptor (uPAR) in cytosols and pellet extracts derived from primary breast tumours. *Br J Cancer* 85(1):85–92. doi:[10.1054/bjoc.2001.1867](https://doi.org/10.1054/bjoc.2001.1867)
 21. Thurison T, Christensen IJ, Lund IK, Nielsen HJ, Hoyer-Hansen G (2015) Circulating intact and cleaved forms of the urokinase-type plasminogen activator receptor: biological variation, reference intervals and clinical useful cut-points. *Clin Chim Acta* 439:84–90. doi:[10.1016/j.cca.2014.10.004](https://doi.org/10.1016/j.cca.2014.10.004)
 22. Usher PA, Thomsen OF, Iversen P, Johnsen M, Brunner N, Hoyer-Hansen G, Andreasen P, Dano K, Nielsen BS (2005) Expression of urokinase plasminogen activator, its receptor and type-1 inhibitor in malignant and benign prostate tissue. *Int J Cancer* 113(6):870–880. doi:[10.1002/ijc.20665](https://doi.org/10.1002/ijc.20665)
 23. Gavrilov V, Kenzior O, Evans M, Calaluce R, Folk W (2001) Expression of urokinase plasminogen activator and receptor in conjunction with the ets family and AP-1 complex transcription factors in high grade prostate cancers. *Eur J Cancer* 37:1033–1040
 24. Kumano M, Miyake H, Muramaki M, Furukawa J, Takenaka A, Fujisawa M (2009) Expression of urokinase-type plasminogen activator system in prostate cancer: correlation with clinicopathological outcomes in patients undergoing radical prostatectomy. *Urol Oncol* 27(2):180–186. doi:[10.1016/j.urolonc.2008.01.012](https://doi.org/10.1016/j.urolonc.2008.01.012)
 25. Cozzi PJ, Wang J, Delprado W, Madigan MC, Fairly S, Russell PJ, Li Y (2006) Evaluation of urokinase plasminogen activator and its receptor in different grades of human prostate cancer. *Hum Pathol* 37(11):1442–1451. doi:[10.1016/j.humpath.2006.05.002](https://doi.org/10.1016/j.humpath.2006.05.002)
 26. Gupta A, Lotan Y, Ashfaq R, Roehrborn CG, Raj GV, Aragaki CC, Montorsi F, Shariat SF (2009) Predictive value of the differential expression of the urokinase plasminogen activation axis in radical prostatectomy patients. *Eur Urol* 55(5):1124–1133. doi:[10.1016/j.eururo.2008.06.054](https://doi.org/10.1016/j.eururo.2008.06.054)
 27. Al-Janabi O, Taubert H, Lohse-Fischer A, Frohner M, Wach S, Stohr R, Keck B, Burger M, Wieland W, Erdmann K, Wirth MP, Wullich B, Baretton G, Magdolen V, Kotzsch M, Fussel S (2014) Association of tissue mRNA and serum antigen levels of members of the urokinase-type plasminogen activator system with clinical and prognostic parameters in prostate cancer. *BioMed Res Int* 2014:972587. doi:[10.1155/2014/972587](https://doi.org/10.1155/2014/972587)
 28. Riddick AC, Shukla CJ, Pennington CJ, Bass R, Nuttall RK, Hogan A, Sethia KK, Ellis V, Collins AT, Maitland NJ, Ball RY, Edwards DR (2005) Identification of degradome components associated with prostate cancer progression by expression analysis of human prostatic tissues. *Br J Cancer* 92(12):2171–2180. doi:[10.1038/sj.bjc.6602630](https://doi.org/10.1038/sj.bjc.6602630)
 29. Miyake H, Hara I, Yamanaka K, Gohji K, Arakawa S, Kamidono S (1999) Elevation of serum levels of urokinase-type plasminogen activator and its receptor is associated with disease progression and prognosis in patients with prostate cancer. *Prostate* 39(2):123–129. doi:[10.1002/\(SICI\)1097-0045\(19990501\)39:2<123::AID-PROS7>3.0.CO;2-2](https://doi.org/10.1002/(SICI)1097-0045(19990501)39:2<123::AID-PROS7>3.0.CO;2-2)

30. Shariat SF, Roehrborn CG, McConnell JD, Park S, Alam N, Wheeler TM, Slawin KM (2007) Association of the circulating levels of the urokinase system of plasminogen activation with the presence of prostate cancer and invasion, progression, and metastasis. *J Clin Oncol* 25(4):349–355. doi:[10.1200/JCO.2006.05.6853](https://doi.org/10.1200/JCO.2006.05.6853)
31. Lippert B, Berg K, Hoejer-Hansen G, Lund I, Iversen P, Christensen I, Brasso K, Roeder M (2016) Copenhagen uPAR prostate cancer (CuPCa) database: protocol and early results. *Biomark Med* 10(2):209–216
32. Yang Y, Adelstein SJ, Kassis AI (2011) General approach to identifying potential targets for cancer imaging by integrated bioinformatics analysis of publicly available genomic profiles. *Mol Imaging* 10(2):123–134
33. Shah RB, Bentley J, Jeffery Z, DeMarzo AM (2015) Heterogeneity of PTEN and ERG expression in prostate cancer on core needle biopsies: implications for cancer risk stratification and biomarker sampling. *Hum Pathol* 46(5):698–706. doi:[10.1016/j.humpath.2015.01.008](https://doi.org/10.1016/j.humpath.2015.01.008)
34. Kriegbaum MC, Persson M, Haldager L, Alpizar-Alpizar W, Jacobsen B, Gardsvoll H, Kjaer A, Ploug M (2011) Rational targeting of the urokinase receptor (uPAR): development of antagonists and non-invasive imaging probes. *Curr Drug Targets* 12(12):1711–1728
35. Li ZB, Niu G, Wang H, He L, Yang L, Ploug M, Chen X (2008) Imaging of urokinase-type plasminogen activator receptor expression using a ⁶⁴Cu-labeled linear peptide antagonist by microPET. *Clin Cancer Res* 14(15):4758–4766. doi:[10.1158/1078-0432.CCR-07-4434](https://doi.org/10.1158/1078-0432.CCR-07-4434)
36. Ploug M, Ostergaard S, Gardsvoll H, Kovalski K, Holst-Hansen C, Holm A, Ossowski L, Dano K (2001) Peptide-derived antagonists of the urokinase receptor. affinity maturation by combinatorial chemistry, identification of functional epitopes, and inhibitory effect on cancer cell intravasation. *Biochemistry* 40(40):12157–12168
37. Persson M, Madsen J, Ostergaard S, Jensen MM, Jorgensen JT, Juhl K, Lehmann C, Ploug M, Kjaer A (2012) Quantitative PET of human urokinase-type plasminogen activator receptor with ⁶⁴Cu-DOTA-AE105: implications for visualizing cancer invasion. *J Nucl Med* 53(1):138–145. doi:[10.2967/jnumed.110.083386](https://doi.org/10.2967/jnumed.110.083386)
38. Persson M, Madsen J, Ostergaard S, Ploug M, Kjaer A (2012) (68) Ga-labeling and in vivo evaluation of a uPAR binding DOTA- and NODAGA-conjugated peptide for PET imaging of invasive cancers. *Nucl Med Biol* 39(4):560–569. doi:[10.1016/j.nucmedbio.2011.10.011](https://doi.org/10.1016/j.nucmedbio.2011.10.011)
39. Persson M, Hosseini M, Madsen J, Jorgensen TJ, Jensen KJ, Kjaer A, Ploug M (2013) Improved PET imaging of uPAR expression using new (64) Cu-labeled cross-bridged peptide ligands: comparative in vitro and in vivo studies. *Theranostics* 3(9):618–632. doi:[10.7150/thno.6810](https://doi.org/10.7150/thno.6810)
40. Persson M, Nedergaard MK, Brandt-Larsen M, Skovgaard D, Jorgensen JT, Michaelsen SR, Madsen J, Lassen U, Poulsen HS, Kjaer A (2016) Urokinase-type plasminogen activator receptor as a potential PET biomarker in glioblastoma. *J Nucl Med* 57(2):272–278. doi:[10.2967/jnumed.115.161703](https://doi.org/10.2967/jnumed.115.161703)
41. Boswell CA, Regino CA, Baidoo KE, Wong KJ, Bumb A, Xu H, Milenic DE, Kelley JA, Lai CC, Brechbiel MW (2008) Synthesis of a cross-bridged cyclam derivative for peptide conjugation and ⁶⁴Cu radiolabeling. *Bioconjug Chem* 19(7):1476–1484. doi:[10.1021/bc800039e](https://doi.org/10.1021/bc800039e)
42. Bass LA, Wang M, Welch MJ, Anderson CJ (2000) In vivo transchelation of copper-64 from TETA-octreotide to superoxide dismutase in rat liver. *Bioconjug Chem* 11(4):527–532
43. Persson M, El Ali HH, Binderup T, Pfeifer A, Madsen J, Rasmussen P, Kjaer A (2014) Dosimetry of ⁶⁴Cu-DOTA-AE105, a PET tracer for uPAR imaging. *Nucl Med Biol* 41(3):290–295. doi:[10.1016/j.nucmedbio.2013.12.007](https://doi.org/10.1016/j.nucmedbio.2013.12.007)
44. Persson M, Skovgaard D, Brandt-Larsen M, Christensen C, Madsen J, Nielsen CH, Thurison T, Klausen TL, Holm S, Loft A, Berthelsen AK, Ploug M, Pappot H, Brasso K, Kroman N, Hojgaard L, Kjaer A (2015) First-in-human uPAR PET: imaging of cancer aggressiveness. *Theranostics* 5(12):1303–1316. doi:[10.7150/thno.12956](https://doi.org/10.7150/thno.12956)
45. Shariat S, Roehrborn CG (2008) Using biopsy to detect prostate cancer. *Rev Urol* 10(4):262–280
46. Maurer T, Eiber M, Schwaiger M, Gschwend JE (2016) Current use of PSMA-PET in prostate cancer management. *Nat Rev Urol* 13(4):226–235. doi:[10.1038/nrurol.2016.26](https://doi.org/10.1038/nrurol.2016.26)
47. Rabbani SA, Ateeq B, Arakelian A, Valentino ML, Shaw DE, Dauffenbach LM, Kerfoot CA, Mazar AP (2010) An anti-urokinase plasminogen activator receptor antibody (ATN-658) blocks prostate cancer invasion, migration, growth, and experimental skeletal metastasis in vitro and in vivo. *Neoplasia* 12(10):778–788
48. Persson M, Juhl K, Rasmussen P, Brandt-Larsen M, Madsen J, Ploug M, Kjaer A (2014) uPAR targeted radionuclide therapy with (177) Lu-DOTA-AE105 inhibits dissemination of metastatic prostate cancer. *Mol Pharm* 11(8):2796–2806. doi:[10.1021/mp500177c](https://doi.org/10.1021/mp500177c)
49. Brabander T, Teunissen JJ, Van Eijck CH, Franssen GJ, Feelders RA, de Herder WW, Kwekkeboom DJ (2016) Peptide receptor radionuclide therapy of neuroendocrine tumours. *Best Pract Res Clin Endocrinol Metab* 30(1):103–114. doi:[10.1016/j.beem.2015.10.005](https://doi.org/10.1016/j.beem.2015.10.005)
50. Humm JL, Sartor O, Parker C, Bruland OS, Macklis R (2015) Radium-223 in the treatment of osteoblastic metastases: a critical clinical review. *Int J Radiat Oncol Biol Phys* 91(5):898–906. doi:[10.1016/j.ijrobp.2014.12.061](https://doi.org/10.1016/j.ijrobp.2014.12.061)
51. Persson M, Rasmussen P, Madsen J, Ploug M, Kjaer A (2012) New peptide receptor radionuclide therapy of invasive cancer cells: in vivo studies using (177)Lu-DOTA-AE105 targeting uPAR in human colorectal cancer xenografts. *Nucl Med Biol*. doi:[10.1016/j.nucmedbio.2012.05.007](https://doi.org/10.1016/j.nucmedbio.2012.05.007)