



Tooth-bleaching - a critical review of the biological aspects

Dahl, J.E.; Pallesen, U.

Published in:
Critical Review of Oral Biology and Medicine

DOI:
[10.1177/154411130301400406](https://doi.org/10.1177/154411130301400406)

Publication date:
2003

Document version
Publisher's PDF, also known as Version of record

Citation for published version (APA):
Dahl, J. E., & Pallesen, U. (2003). Tooth-bleaching - a critical review of the biological aspects. *Critical Review of Oral Biology and Medicine*, 14(4), 292-304. <https://doi.org/10.1177/154411130301400406>

TOOTH BLEACHING—A CRITICAL REVIEW OF THE BIOLOGICAL ASPECTS

J.E. Dahl*

NIOM-Scandinavian Institute of Dental Materials, Kirkeveien 71B, PO Box 70, N-1305 Haslum, Norway; *corresponding author, jon.dahl@niom.no

U. Pallesen

Institute of Odontology, Faculty of Health Sciences, University of Copenhagen, Denmark

ABSTRACT: Present tooth-bleaching techniques are based upon hydrogen peroxide as the active agent. It is applied directly, or produced in a chemical reaction from sodium perborate or carbamide peroxide. More than 90% immediate success has been reported for intracoronal bleaching of non-vital teeth, and in the period of 1-8 years' observation time, from 10 to 40% of the initially successfully treated teeth needed re-treatment. Cervical root resorption is a possible consequence of internal bleaching and is more frequently observed in teeth treated with the thermo-catalytic procedure. When the external tooth-bleaching technique is used, the first subjective change in tooth color may be observed after 2-4 nights of tooth bleaching, and more than 90% satisfactory results have been reported. Tooth sensitivity is a common side-effect of external tooth bleaching observed in 15%-78% of the patients, but clinical studies addressing the risk of other adverse effects are lacking. Direct contact with hydrogen peroxide induced genotoxic effects in bacteria and cultured cells, whereas the effect was reduced or abolished in the presence of metabolizing enzymes. Several tumor-promoting studies, including the hamster cheek pouch model, indicated that hydrogen peroxide might act as a promoter. Multiple exposures of hydrogen peroxide have resulted in localized effects on the gastric mucosa, decreased food consumption, reduced weight gain, and blood chemistry changes in mice and rats. Our risk assessment revealed that a sufficient safety level was not reached in certain clinical situations of external tooth bleaching, such as bleaching one tooth arch with 35% carbamide peroxide, using several applications *per* day of 22% carbamide peroxide, and bleaching both arches simultaneously with 22% carbamide peroxide. The recommendation is to avoid using concentrations higher than 10% carbamide peroxide when one performs external bleaching. We advocate a selective use of external tooth bleaching based on high ethical standards and professional judgment.

Key words. Enamel, esthetics, ethics, toxicology.

(I) Introduction

Tooth discoloration varies in etiology, appearance, localization, severity, and adherence to tooth structure. It may be classified as intrinsic, extrinsic, and a combination of both (Hattab *et al.*, 1999). Intrinsic discoloration is caused by incorporation of chromatogenic material into dentin and enamel during odontogenesis or after eruption. Exposure to high levels of fluoride, tetracycline administration, inherited developmental disorders, and trauma to the developing tooth may result in pre-eruptive discoloration. After eruption of the tooth, aging, pulp necrosis, and iatrogenesis are the main causes of intrinsic discoloration. Coffee, tea, red wine, carrots, oranges, and tobacco give rise to extrinsic stain (Hattab *et al.*, 1999; Watts and Addy, 2001). Wear of the tooth structure, deposition of secondary dentin due to aging (Watts and Addy, 2001) or as a consequence of pulp inflammation, and dentin sclerosis affect the light-transmitting properties of teeth, resulting in a gradual darkening of the teeth.

Scaling and polishing of the teeth remove many extrinsic stains. For more stubborn extrinsic discoloration and intrinsic stain, various bleaching techniques may be attempted. Tooth bleaching can be performed externally, termed night guard vital bleaching or vital tooth bleaching, or intracorally in root-filled teeth, called non-vital tooth bleaching. The aims of the present paper are to review critically the literature on the biological aspects of tooth bleaching, including efficacy and side-effects of such treatments. In addition, the safety of vital tooth bleaching is especially addressed.

(II) History of Bleaching

Bleaching of discolored, pulpless teeth was first described in 1864 (Truman, 1864), and a variety of medicaments such as chloride, sodium hypochlorite, sodium perborate, and hydrogen peroxide has been used, alone, in combination, and with and without heat activation (Howell, 1980). The "walking bleach" technique that was introduced in 1961 involved placement of a mixture of sodium perborate and water into the pulp chamber that was sealed off between the patient's visits to the clinician (Spasser, 1961). The method was later modified and water replaced by 30-35% hydrogen peroxide, to improve the whitening effect (Nutting and Poe, 1963). The observation that carbamide peroxide caused lightening of the teeth was made in the late 1960s by an orthodontist who had prescribed an antiseptic containing 10% carbamide peroxide to be used in a tray for the treatment of gingivitis (Haywood, 1991). The observation was communicated to other colleagues and must be regarded as the beginning of the night guard bleaching era. More than 20 years later, the method describing the use of 10% carbamide peroxide in a mouth guard to be worn overnight for lightening tooth color was published (Haywood and Heymann, 1989).

(III) Medicaments

Tooth bleaching today is based upon hydrogen peroxide (CAS No 7722-84-1) as the active agent. Hydrogen peroxide may be applied directly, or produced in a chemical reaction from sodium perborate (CAS No. 7632-04-4) (Hägg, 1969) or carbamide

peroxide (CAS No. 124-43-6) (Budavari *et al.*, 1989) (Fig. 1). Hydrogen peroxide acts as a strong oxidizing agent through the formation of free radicals (Gregus and Klaassen, 1995), reactive oxygen molecules, and hydrogen peroxide anions (Cotton and Wilkinson, 1972) (Fig. 1). These reactive molecules attack the long-chained, dark-colored chromophore molecules and split them into smaller, less colored, and more diffusible molecules. Carbamide peroxide also yields urea (Budavari *et al.*, 1989) that theoretically can be further decomposed to carbon dioxide and ammonia. It is unclear, however, how much ammonia is formed during tooth bleaching with carbamide peroxide. The high pH of ammonia facilitates the bleaching procedure (Sun, 2000). This can be explained by the fact that, in a basic solution, lower activation energy is required for the formation of free radicals from hydrogen peroxide, and the reaction rate is higher, resulting in an improved yield compared with an acidic environment (Cotton and Wilkinson, 1972). The outcome of the bleaching procedure depends mainly on the concentration of the bleaching agent, the ability of the agent to reach the chromophore molecules, and the duration and number of times the agent is in contact with chromophore molecules.

(IV) Non-vital Tooth Bleaching

(IV-1) METHODS

Intracoronary bleaching is a conservative alternative to the more invasive esthetic treatment of non-vital discolored teeth. Careful examination is necessary, since the method requires healthy periodontal tissues and a root canal that is properly obturated to prevent the bleaching agent from reaching the periapical tissues (Baratieri *et al.*, 1995). Both hydrogen peroxide and sodium perborate have been used, and various heat sources have been applied to speed up the reaction and improve the bleaching effect (Howell, 1980). A combination of sodium perborate and water (Spasser, 1961; Holmstrup *et al.*, 1988) or hydrogen peroxide (Nutting and Poe, 1963) has been used in the "walking bleach" technique. The medicament is placed in the pulp chamber, sealed, left for 3-7 days, and is thereafter replaced regularly until acceptable lightening is achieved. If the tooth has not responded satisfactorily after 2-3 treatments, the "walking bleach" technique can be supplemented with an in-office bleaching procedure (Baratieri *et al.*, 1995). The treatment may continue until an acceptable result is obtained (Fig. 2). A modification of the method that reduces the number of in-office appointments has been suggested (Liebenberg, 1997; Caughman *et al.*, 1999). Access to the pulp chamber is gained by removal of the coronal restoration and the coronal part of the root filling. The remaining root filling is sealed off with glass-ionomer cement. The patient places the bleaching agent, usually 10% carbamide peroxide, intracoronally at regular intervals and covers the lingual aspect of the tooth with a plastic splint. In this method, the pulp chamber is left unsealed during the weeks of treatment.

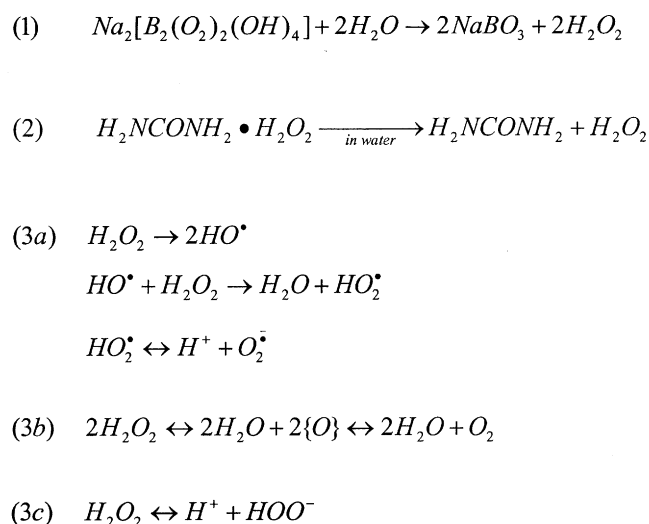

Figure 1. The formation of hydrogen peroxide from sodium perborate (Eq. 1) (Hägg, 1969) and from carbamide peroxide (Eq. 2) (Budavari *et al.*, 1989). Hydrogen peroxide forms free radicals like hydroxyl and perhydroxyl radicals, and superoxide anions (Eq. 3a) (Gregus and Klaassen, 1995), reactive oxygen molecules that are unstable and transformed to oxygen (Eq. 3b) (Cotton and Wilkinson, 1972), and hydrogen peroxide anions (Eq. 3c) (Cotton and Wilkinson, 1972).

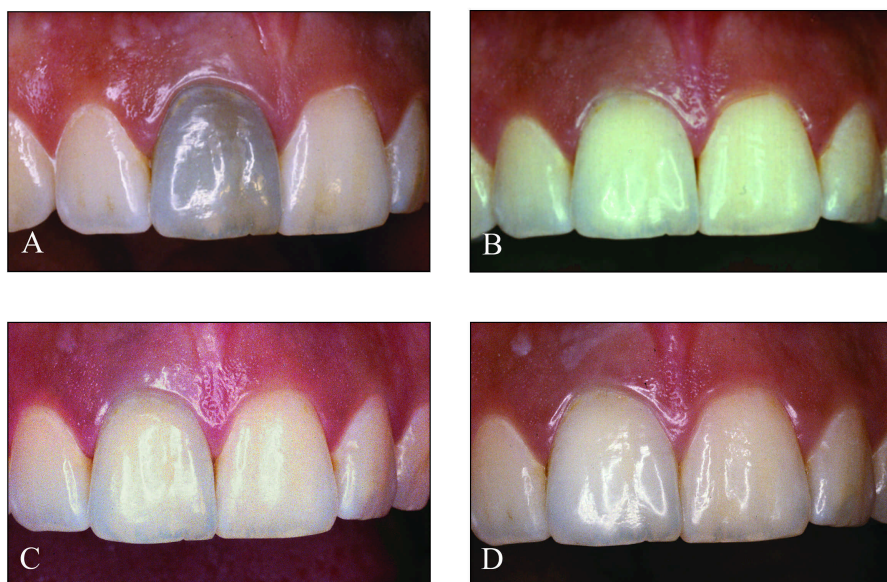

Figure 2. Non-vital tooth bleaching of a discolored tooth in a 21-year-old woman. The tooth had been endodontically treated 6 yrs earlier due to trauma. A slight discoloration, which subsequently became more intense, was visible immediately after the endodontic treatment. (A) Tooth #11 with a dark blue discoloration. (B) The result after 3 wks of internal bleaching with sodium perborate suspended in water and a weekly change of bleaching agent. (C) 5 yrs after internal bleaching. Only slight discoloration is visible, and no re-treatment was necessary. (D) 10 yrs after internal bleaching. Recurrence of the discoloration is visible, and the patient needed re-treatment. The relapse after 10 yrs, however, was not as severe as the discoloration before bleaching, and the tooth could be re-bleached to a satisfying result. Although intercoronal bleaching does not have—as do most other treatments—indefinite durability, the long-term aesthetic and biological results of this treatment are considered to be of high quality.



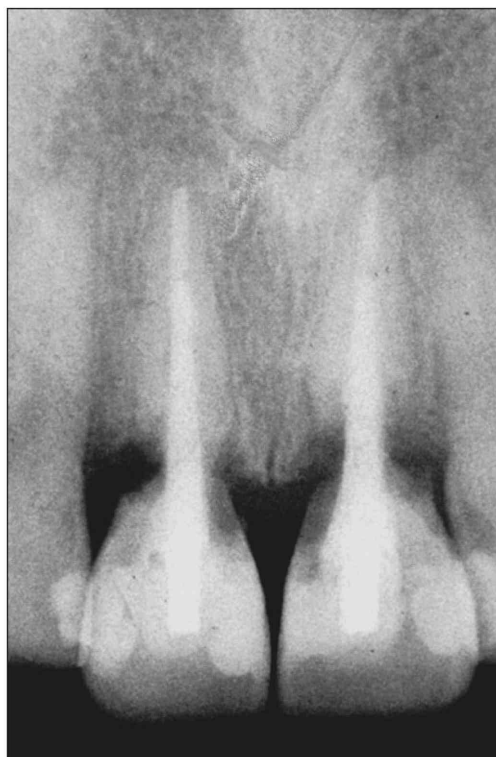

Figure 3. External root resorption after internal bleaching of teeth #11 and #21. Both teeth had been endodontically treated due to caries 14 yrs earlier. No history of trauma was reported. Two years after endodontic treatment, both teeth were internally bleached by sodium perborate and 3% hydrogen peroxide. Due to an unsatisfactory bleaching result after 3 wks, the treatment was supplemented with in-office bleaching with 30% hydrogen peroxide and heat two times for 30 min each, with an interval of one week. External root resorption was diagnosed 12 yrs later.

If the seal of the root-filling leaks, contamination of the periapical tissue may lead to endodontic treatment failure, the residual bleaching agent will be ingested due to insufficient rinse of the sticky gel, and intracoronary dentin will be subject to discoloration from pigments in foods or beverages. The chair time saved with this bleaching method does not compensate for the adverse biological consequences.

(IV-2) EFFICACY

The efficacy of the different medicaments used for internal tooth bleaching has been evaluated *in vitro* on artificially stained teeth. After 14 days (Rotstein *et al.*, 1991c) and one year (Rotstein *et al.*, 1993), there was no difference in the shade of the teeth bleached with sodium perborate in 30% hydrogen peroxide, sodium perborate in 3% hydrogen peroxide, or sodium perborate in water. Concurring results were found in a study with sodium perborate mixed with 30% hydrogen peroxide or water and evaluated after 7, 14, and 21 days of treatment (Ari and Üngör, 2002). Increased lightening of the teeth was observed with longer bleaching time, but otherwise no difference was reported. The results with sodium perborate in 30% hydrogen peroxide (93% of the artificially stained and bleached teeth recovered their initial shade) were better than those

obtained with sodium perborate in water (53% recovered) (Ho and Goerig, 1989). Artificially stained extracted teeth were used for comparison of the outcome of the "walking bleach" method (sodium perborate in 35% hydrogen peroxide), the thermo-catalytic method (heating a pellet soaked with 35% hydrogen peroxide), and a combination of the two methods (Freccia *et al.*, 1982). No difference was observed between the bleaching methods used. The immediate results after intracoronary bleaching with 10% carbamide peroxide were better than those with sodium perborate in 30% hydrogen peroxide (Vachon *et al.*, 1998). The final outcome after 3 treatments over 14 days was beneficial with sodium perborate in 30% hydrogen peroxide, but none of the teeth attained their initial shade (Vachon *et al.*, 1998). The conclusion of the above *in vitro* studies was that sodium perborate in water, sodium perborate in 3 and 30% hydrogen peroxide, and 10% carbamide peroxide were efficient for internal bleaching of non-vital teeth. It must be taken into consideration, however, that the conclusion is based on artificially stained teeth and that the clinical situation may give different results.

(IV-3) ESTHETIC RESULTS

The evaluation of the esthetic outcome of a bleaching treatment is subjective, and the patient's opinion may differ from that of the dental surgeon (Glockner *et al.*, 1999). In addition, different terms and definitions of the outcomes have been applied which make comparisons between studies difficult (Friedman *et al.*, 1988; Holmstrup *et al.*, 1988; Glockner *et al.*, 1999). Immediate treatment success has usually been defined as no or slight deviation in color between the treated and non-treated teeth. More than 90% immediate success has been reported with the thermo-catalytic method (Howell, 1980) or the conventional "walking bleach" procedure (Holmstrup *et al.*, 1988). The failure rate may be useful in determining the long-term esthetic results of internal bleaching. Failure, however, has not been defined in the different long-term studies (Brown, 1965; Friedman *et al.*, 1988; Holmstrup *et al.*, 1988; Glockner *et al.*, 1999), but the intuitive definition is "teeth that need to be re-treated". The need for re-treatment increased with the observation time, *i.e.*, 10% after 1 to 2 years (Friedman *et al.*, 1988), 20-25% after 3 to 5 years (Brown, 1965; Holmstrup *et al.*, 1988), and 40% failure in teeth observed up to 8 years (Friedman *et al.*, 1988). In a more recent study, a 7% failure rate was reported after 5 years, but the majority of cases in this study were defined as ideal for bleaching (no other filling than the palatal endodontic opening) (Glockner *et al.*, 1999). A study of endodontically treated, internally bleached tetracycline-stained teeth that were followed for 3-15 years showed that four out of 20 patients needed re-treatment (Abou-Rass, 1998). At present, no study has provided a good predictor for the long-term outcome of internal bleaching. It appears that teeth with multiple fillings are not ideal candidates for the procedure (Howell, 1980; Glockner *et al.*, 1999).

(IV-4) ADVERSE EFFECTS

Cervical root resorption (Fig. 3) is an inflammatory-mediated external resorption of the root, which can be seen after trauma and following intracoronary bleaching (Friedman *et al.*, 1988). A review of published case reports on cervical root resorption revealed 22 such cases following intracoronary bleaching (Table 1). Table 1 summarizes the results of 4 follow-up studies. Fifty-eight bleached (30% H₂O₂ and heated) pulpless teeth were followed for 1-8 years, and 4 cases (7%) of external root resorption

TABLE 1
Internal Tooth Bleaching and Cervical Root Resorption

Type of Study	Bleaching Procedure	Observation Time	No. of Patients	No. of Teeth	Trauma	Cervical Resorption	Reference
Case report	WB ^a			2 teeth	2 teeth	all teeth	Latcham, 1986, 1991
Case report	WB ^b			1 tooth	1 tooth	all teeth	Goon <i>et al.</i> , 1986
Case report	WB+TC ^c			18 teeth	15 teeth	all teeth	Harrington and Natkin, 1979; Lado <i>et al.</i> , 1983; Cvek and Lindvall, 1985; Gimlin and Schindler, 1990; Al-Nazhan, 1991
Follow-up ^d	WB ^e	3-15 yrs	20	112	No	0%	Abou-Rass, 1998
Follow-up ^d	WB ^f	4 yrs	31	248	No	0%	Anitua <i>et al.</i> , 1990
Follow-up	WB ^g	3 yrs	86	95	96%	0%	Holmstrup <i>et al.</i> , 1988
Follow-up	WB, TC, WB+TC ^h	1-8 yrs	46	58	38% ⁱ	6.9%	Friedman <i>et al.</i> , 1988

^a WB = "walking bleach" technique with H₂O₂.

^b WB = "walking bleach" technique with NaBO₃ + 30% H₂O₂.

^c WB+TC = "walking bleach" technique (NaBO₃ + 30% H₂O₂) combined with thermo catalytic treatment.

^d Tetracycline-discolored, intentionally endodontically treated teeth.

^e WB = "walking bleach" technique with NaBO₃ + 30% H₂O₂ replaced once a week.

^f WB = "walking bleach" technique with NaBO₃ + oxygen-water (conc. not given).

^g WB = "walking bleach" technique with NaBO₃ replaced every 10-15 days.

^h WB = "walking bleach" technique with 30% H₂O₂ (cervical resorption, 5.0%); TC = thermo catalytic treatment with 30% H₂O₂ and heat (cervical resorption, 7.6%); WB+TC = combination of the two previously mentioned techniques (cervical resorption, 8.0%).

ⁱ No history of trauma in teeth with cervical resorption.

were observed (Friedman *et al.*, 1988). Another 95 teeth examined three years after treatment by the "walking bleach" technique (sodium perborate in water) revealed no cervical resorption (Holmstrup *et al.*, 1988). In a four-year follow-up of 250 teeth with severe tetracycline discoloration, with sodium perborate in oxygen-water as the bleaching agent, no evidence of external resorption was found (Anitua *et al.*, 1990). An analogous study comprised of 112 teeth bleached with a paste of sodium perborate in 30% hydrogen peroxide and observed for 3-15 years reported no external root resorption (Abou-Rass, 1998).

A high concentration of hydrogen peroxide in combination with heating seemed to promote cervical root resorption (Friedman *et al.*, 1988; Baratieri *et al.*, 1995), in line with observations made in animal experiments (Madison and Walton, 1990; Rotstein *et al.*, 1991b; Heller *et al.*, 1992). The underlying mechanism for this effect is unclear, but it has been suggested that the bleaching agent reaches the periodontal tissue through the dentinal tubules and initiates an inflammatory reaction (Cvek and Lindvall, 1985). It has also been speculated that the peroxide, by diffusing through the dentinal tubules, denatures the dentin, which then becomes an immunologically different tissue and is attacked as a foreign body (Lado *et al.*, 1983). Frequently, the resorption was diagnosed several years after the bleaching (Lado *et al.*, 1983; Friedmann *et al.*, 1988). *In vitro* studies using extracted teeth showed that hydrogen peroxide placed in the pulp chamber penetrated the dentin (Rotstein, 1991) and that heat increased the penetration (Rotstein *et al.*, 1991d). The penetration has been found, *in vitro*, to be higher in teeth with cervical defects of the cementum (Rotstein *et al.*, 1991a). Hydrogen peroxide also increased dentin permeability (Heling *et al.*, 1995), and that may enhance the effects of hydrogen peroxide following repeated exposures. Based on the cited literature, the use of a thermo-catalytic bleaching procedure in teeth

with cervical defects of the cementum constitutes a risk factor for the development of cervical resorption. In addition, efficacy studies have shown that 30% hydrogen peroxide was not essential to the attainment of an acceptable treatment outcome.

Tooth crown fracture has also been observed after intra-coronal bleaching (Grevstad, 1981), most probably due to extensive removal of the intracoronal dentin. In addition, intra-coronal bleaching with 30% hydrogen peroxide has been found to reduce the micro-hardness of dentin and enamel (Lewinstein *et al.*, 1994) and weaken the mechanical properties of the dentin (Chng *et al.*, 2002).

(V) External Tooth Bleaching

(V-1) METHODS

Vital tooth bleaching can be performed at home and in-office. Four different approaches for tooth whitening have been recognized and reviewed by Barghi (1998): (1) dentist-administered bleaching—the use of a high concentration of hydrogen peroxide (from 35 to 50%) or carbamide peroxide (from 35 to 40%), often supplemented with a heat source; (2) dentist-supervised bleaching—by means of a bleaching tray loaded with high concentrations of carbamide peroxide (from 35 to 40%) that is placed in the patient's mouth for 30 min to 2 hrs while the patient is in the dental office; (3) dentist-provided bleaching—known as "at-home" or "night-guard" bleaching and administered by the patient applying from 5 to 22% solution of carbamide peroxide in a custom-made tray; and (4) over-the-counter products, often based on carbamide peroxide or hydrogen peroxide of various concentrations and placed in a pre-fabricated tray, or by the recently introduced strips (Gerlach, 2000), both to be adjusted by the user.

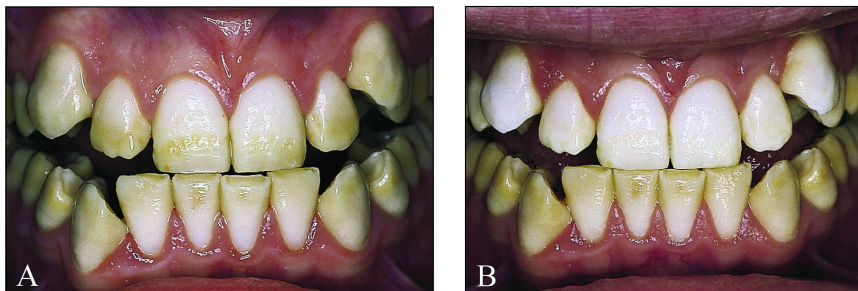

Figure 4. External at-home bleaching of discolored teeth in a 13-year-old girl diagnosed with amelogenesis imperfecta. **(A)** Before treatment, an intense yellowish discoloration of all teeth was visible. Pigments from foods and beverages had penetrated the hypomineralized enamel. **(B)** The result after dentist-guided at-home bleaching of the maxillary anterior teeth (#14, 13, 12, 11, 21, 22, 23, 24) with 10% carbamide peroxide twice daily for 30 min each and for two consecutive weeks. The yellowish discoloration was eliminated in the bleached teeth.

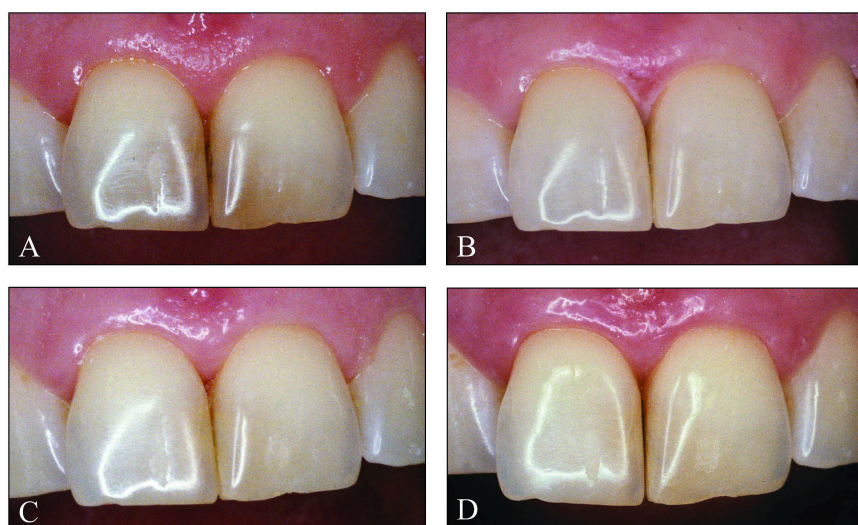

Figure 5. External in-office bleaching of teeth #11 and #21 in a 52-year-old woman. **(A)** Both teeth had become discolored in the mesial part after restoration of small Class II cavities with composite resin material 20 years previously. This is a known side-effect of some of the first-introduced composite materials. Replacement of the restorations with a new composite material did not remove the discoloration located in the surrounding dentin and enamel. **(B)** The result after external in-office bleaching with 35% hydrogen peroxide and heat (from two light-curing units) twice and for 30 min each with an interval of one week. Although the restorations were not removed during treatment, an acceptable result was obtained. **(C)** The result 4 yrs after bleaching. Only slight relapse was visible. **(D)** 8 yrs after bleaching. A moderate recurrence of discoloration is visible, but the patient did not need re-treatment.

(V-2) EFFICACY AND ESTHETIC RESULTS

Data on the efficacy and duration of external tooth bleaching are mostly related to case presentations, and only a few clinical studies are available for review. It is generally advocated that most teeth are susceptible to bleaching (Figs. 4, 5), provided that the treatment is carried out for a sufficiently long time (Haywood, 1996; Goldstein, 1997; Heymann, 1997; Dunn, 1998; Leonard, 1998). The first subjective change in tooth color was observed after 2-4 nights of tooth bleaching with 10% carbamide peroxide (Tam, 1999a). In a clinical study of night-guard vital bleaching for 6 wks (10% carbamide peroxide), 92%

of the 38 patients experienced some lightening of the treated teeth (Haywood *et al.*, 1994). The patients were followed up by mailed questionnaires, and 74% of the 26 respondents and 62% of the 23 respondents experienced no or slight reversal in color after 1.5 and 3 years, respectively. A follow-up of 30 patients whose teeth were bleached with 10% carbamide peroxide revealed that 43% perceived their tooth color as stable 10 yrs after bleaching (Ritter *et al.*, 2002). Another clinical trial examined the effects of the use of 10% carbamide peroxide nightly for 2 wks, and found, on an average, that the teeth were eight shade units lighter on the Vita shade guide, calibrated according to lightness value (Swift *et al.*, 1999). Two years' follow-up revealed that the teeth, on average, darkened two units on this shade guide, and that the regression occurred during the first 6 months after bleaching. No patients found it necessary to re-bleach their teeth. Use of 20% carbamide peroxide resulted in lighter teeth than with 7.5% hydrogen peroxide when evaluated immediately after termination of a 14-day at-home bleaching procedure (Mokhlis *et al.*, 2000). However, no difference between the two treatments with regard to tooth lightness was observed 10 wks later. In a small study which compared bleaching strips and 10% carbamide peroxide in trays, it was claimed that the bleaching strips were more efficient (Sagel *et al.*, 2002), but others have not confirmed this finding, and there are no long-term follow-up data on this issue.

(V-3) LOCAL SIDE-EFFECTS

Tooth sensitivity

Tooth sensitivity is a common side-effect of external tooth bleaching (Tam, 1999b) (Table 2). Data from various studies of 10% carbamide peroxide indicate that from 15 to 65% of the patients reported increased tooth sensitivity (Haywood *et al.*, 1994; Schulte *et al.*, 1994; Leonard *et al.*, 1997; Tam, 1999a). Higher incidence of tooth sensitivity (from 67 to 78%) was reported after in-office bleaching with hydrogen peroxide in combination with heat (Cohen and Chase, 1979; Nathanson and Parra, 1987). Tooth sensitivity normally persists for up to 4 days after the cessation of bleaching treatment (Cohen and Chase, 1979; Schulte *et al.*, 1994), but a longer duration of up to 39 days has been reported (Leonard *et al.*, 1997; Tam, 1999a). In a clinical study that compared two different brands of 10% carbamide peroxide bleaching agent, 55% of the 64 patients reported tooth sensitivity and/or gingival irritation, and 20% of those who experienced side-effects terminated the treatment due to discomfort (Leonard *et al.*, 1997).

The mechanisms that would account for the tooth sensitivity after external tooth bleaching have not yet been fully established. *In vitro* experiments have shown that peroxide penetrated enamel and dentin and entered the pulp chamber (Thitinthapan *et al.*, 1999), and that the penetration of

TABLE 2
External Tooth Bleaching and Hypersensitivity Reactions

Type of Treatment	Bleaching Procedure	Duration of Study	No. of Treated Patients	No. of Untreated Controls	Incidence of Hypersensitivity Reactions	Reference
In-office	30% H ₂ O ₂ + heat, 3 visits of 30 min during 3 wks	30 days	19	0	78%	Cohen and Chase, 1979
In-office	35% H ₂ O ₂ + heat, 2-6 visits of 30 min	ni ^a	15	0	67%	Nathanson and Parra, 1987
At-home	10% carbamide peroxide, 2 hrs or overnight	28 days	28	0	15% ^b	Schulte <i>et al.</i> , 1994
At-home	10% carbamide peroxide, overnight	14 days	24	0	64%	Tam, 1999a
At-home	10% carbamide peroxide, day or night	6 wks	37	0	38%	Leonard <i>et al.</i> , 1997
At-home	10% carbamide peroxide, 6-8 hrs/day with solution changes	6 wks	38	0	52%	Leonard <i>et al.</i> , 1997
At-home	10% carbamide peroxide, day + night or day with solution changes	6 wks	27	0	78% ^c	Leonard <i>et al.</i> , 1997

^a ni = no information given.

^b These patients terminated the study due to hypersensitivity, and there is no information about hypersensitivity reactions in the patients who completed the treatment.

^c The duration of symptoms was also longer in this group where the solution was changed compared with the group treated daytime or night time without the solution being changed.

restored teeth was higher than that of intact teeth (Gökay *et al.*, 2000). The amount of peroxide detected in the pulp chamber was related to the concentration of hydrogen peroxide in the preparations applied (Gökay *et al.*, 2000), and also varied among different brands of bleaching agents with the same declared concentration of carbamide peroxide (Thitinanthapan *et al.*, 1999). The concentration of peroxide in the pulp chamber was not determined in the above studies, and the clinical significance of the findings is therefore unclear. Structural pulp damage was not observed in human premolars exposed to 35% hydrogen peroxide *in vivo* and observed up to 30 days before the teeth were extracted and submitted for histological evaluation (Cohen and Chase, 1979; Robertson and Melfi, 1980; Baumgartner *et al.*, 1983). The longest exposure was three times for 30 min each (Cohen and Chase, 1979), and in two of the studies, heat was used to accelerate the bleaching process (Cohen and Chase, 1979; Robertson and Melfi, 1980). Only one study included patient reaction to the treatment, and it reported that 78% of patients suffered from sensitivity to cold and intermittent spontaneous pain lasting up to one day after treatment (Cohen and Chase, 1979). Histological evaluation of the human pulp after vital bleaching overnight with 10% carbamide peroxide revealed mild inflammatory changes in 4 out of 12 teeth after both 4 and 14 days' treatment, and no inflammation in teeth that were bleached with carbamide peroxide for 14 days followed by a "recovery" phase of 14 days (González-Ochoa, 2002).

An *in vivo* study in dogs indicated that hydrogen peroxide alone or in combination with heat caused alterations in odontoblasts and deposition of dentin (Seale *et al.*, 1981). Hemorrhage and inflammation were observed in teeth 3 and 15 days after bleaching, and the pulpal changes were reversed 60

days after the treatment (Seale *et al.*, 1981). In another study, 15-, 30-, and 45-minute treatments with hydrogen peroxide and heat were applied 4 times at two-week intervals, and the dogs were killed at 13, 62, and 92 days following the last treatment (Seale and Wilson, 1985). Histological examination of the pulp of the bleached teeth revealed pathological changes in odontoblast morphology and dentinogenesis at both the 13- and 62-day time points, and the severity of the changes was related to the length of each treatment. Repair of the lesions was observed 92 days after the last treatment (Seale and Wilson, 1985). Tooth sensitivity was also a common symptom in patients who had not bleached their teeth, and their symptom was correlated with gingival recession (Jorgensen and Carroll, 2002). Patients with a previous history of tooth sensitivity may thus have a higher risk for such an adverse effect from external tooth bleaching, and this should be taken into account before treatment begins.

Mucosal irritation

A high concentration of hydrogen peroxide (from 30 to 35%) is caustic to mucous membranes and may cause burns and bleaching of the gingiva. In animal experiments, exposure of the gingiva to 1% H₂O₂ for 6 to 48 hrs resulted in epithelial damage and acute inflammation in the subepithelial connective tissue (Martin *et al.*, 1968). Long-term application of 3% or 30% hydrogen peroxide in the hamster cheek pouch twice weekly resulted in inflammatory changes (Weitzman *et al.*, 1986). In clinical trials that used 10% carbamide peroxide in custom-made trays, from 25 to 40% of the patients reported gingival irritation during treatment (Leonard *et al.*, 1997; Tam, 1999a). It is therefore advisable that the tray be designed to prevent gingival exposure by the use of a firm tray that has contact with

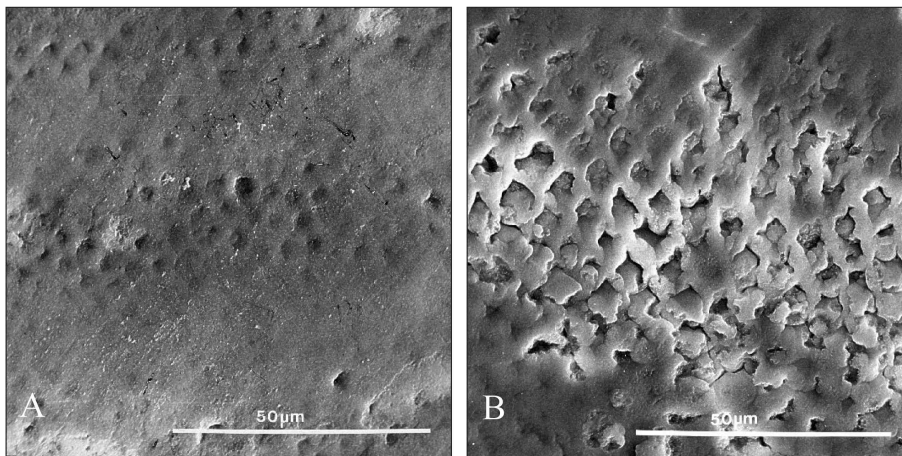

Figure 6. SEM photomicrographs of an enamel surface without (A) and with (B) exposure to a bleaching procedure. The enamel of an extracted human tooth was cleaned with water-spray, and half of the surface was covered with nail varnish (the control). The tooth was then exposed to 10% carbamide peroxide gel for 1 hr two times daily during 3 wks. After each bleaching procedure, the gel was removed by water-spray, and the tooth was stored in water between treatments. At the end of the bleaching period, the nail varnish was removed, and comparative sections of bleached and unbleached enamel were prepared for direct scanning electron microscopy (Holmen *et al.*, 1985). The enamel microstructure of the bleached-enamel surface (B) illustrates an obvious enamel etch caused by the bleaching agent, compared with the unbleached surface (A).

solely the teeth. In this respect, the newly introduced bleaching strips may be unfavorable, since the bleaching gel will come into contact with the gingiva.

Alteration of enamel surface

Morphological alteration of the enamel following tooth bleaching (Fig. 6) has been addressed in several studies. Enamel slabs were subjected to different bleaching agents containing 10% carbamide peroxide for 15 hrs a day, for two- and four-week periods, and evaluated by scanning electron microscopy (Shannon *et al.*, 1993). During the remaining 9 hrs every day, the slabs were exposed to human saliva *in vivo*. Significant surface alterations in enamel topography were observed in slabs treated with the bleaching solutions for 4 wks (Shannon *et al.*, 1993). This finding was confirmed in a study with 30% hydrogen peroxide and 30% hydrogen peroxide mixed with sodium perborate (Ernst *et al.*, 1996). Compared with the untreated control surfaces, the enamel surface exposed to the bleaching agents underwent slight morphologic alterations. Teeth that were bleached *in vivo* with 35% carbamide peroxide (30 min/day for 14 days) lost the aprismatic enamel layer, and the damage was not repaired after 90 days (Bitter, 1998). By infrared spectroscopic analysis, it was found that *in vitro* treatment of extracted teeth with 35% carbamide peroxide for 30 min/day for 4 days changed the inorganic composition of the enamel, whereas 10% and 16% concentrations did not (Oltu and Grgan, 2000). Evaluation of casts made from impressions of teeth bleached with 10% carbamide peroxide for 8-10 hrs/day for 14 days revealed no or minimal changes in the enamel surface (Leonard *et al.*, 2001), which may be due to inadequate reproduction of the minor enamel alterations in the impression. A high concentration of carbamide peroxide was detrimental to enamel surface integrity, but the damage was less than that seen after phosphoric acid etch (Ernst *et al.*, 1996). A clinical

implication of these findings may be that the teeth are more susceptible to extrinsic discoloration after bleaching due to increased surface roughness.

Effects on restorations

Data from laboratory studies documented increased mercury release from dental amalgams exposed to carbamide peroxide solutions for periods ranging from 8 hrs to 14-28 days (Hummert *et al.*, 1993; Rotstein *et al.*, 1997). The amount of mercury released varied with type of amalgam and type of bleaching agent and ranged from 4 times to 30 times higher than in saline controls. It has been suggested that bleaching may increase the solubility of glass-ionomer and other cements (Swift and Perdigo, 1998). Furthermore, the bond strength between enamel and resin-based fillings was reduced in the first 24 hrs after bleaching (Dishmann *et al.*, 1994). After 24 hrs, there was no difference in the strengths of dental composite resin cement bonds to bleached and non-bleached enamel (Homewood *et al.*, 2001). Following bleaching, hydrogen peroxide residuals in the enamel inhibit the polymerization of resin-based materials and thus reduce bond strength (Lai *et al.*, 2002). Therefore, tooth-bleaching agents should not be used prior to restorative treatment with resin-based materials.

(V-4) GENERAL SIDE-EFFECTS

The risk of adverse effects has not been the main focus in the design of clinical studies of external tooth bleaching. For example, for a case-reference study that detects a doubling of the risk for an adverse effect that occurs at a level of 1:1000 in the reference group, the study group must have at least 1000 people, and for detection of a 10% increase in the risk, more than 10,000 people must be enrolled in the study (Bjerre and LeLorier, 2000). In the clinical studies published on tooth bleaching that address adverse effects (Cohen and Chase, 1979; Nathanson and Parra, 1987; Haywood *et al.*, 1994; Schulte *et al.*, 1994; Leonard *et al.*, 1997; Tam, 1999a,b), the number of participants has been small compared with the above numbers, and many studies did not have control groups. Therefore, the potential general adverse effects of external tooth bleaching cannot be assessed at this time.

(V-5) GENOTOXICITY AND CARCINOGENICITY OF BLEACHING AGENTS

The genotoxicity of hydrogen peroxide and of tooth whiteners containing carbamide peroxide has been evaluated (IARC, 1985; ECETOX, 1996; Li, 1996). The consensus arising from these evaluations was that direct contact with hydrogen peroxide induced genotoxic effects in bacteria and cultured cells. When hydrogen peroxide was administered to bacteria or cultured cells in the presence of catalase or other metabolizing enzymes, the effect was reduced or abolished. Testing of hydrogen peroxide for systemic genotoxic effects in animals revealed no evidence of *in vivo* mutagenicity. Since hydroxy radicals,

TABLE 3

Tumorigenic Effects on the Gastro-intestinal Tract after Long-term Exposure to Hydrogen Peroxide

Type of Study and Animals	Exposure	Duration of Exposure	Observation Time	Dose and Effects	Reference
CA ^a , 100 mice	H ₂ O ₂ in drinking water	100 wks	100 wks	Control 9% 0.1% 40% 0.4% 61%	Ito <i>et al.</i> , 1981
CA ^a , 138 mice	H ₂ O ₂ in drinking water	700 days	700 days	duodenal hyperplasia 1% duodenal adenoma 6% duodenal carcinoma 2%	Ito <i>et al.</i> , 1982
CT ^b , 85 mice	H ₂ O ₂ in drinking water	7 months	7 months	duodenal carcinoma 0% duodenal tumors 5.3 ^d 11%	Ito <i>et al.</i> , 1984
PR ^c , 61 rats	(A) MNNG ^f in food (B) MNNG in food + 1% H ₂ O ₂ in drinking water (C) 1% H ₂ O ₂ in drinking water	7 months	7 months	A 0% B 100% C 50%	Takahashi <i>et al.</i> , 1986
				forestomach papillomas 0% fundus hyperplasia 38% pylorus carcinomas 10% duodenal carcinomas 0%	

^a CA = carcinogenicity study.

^b CT = chronic toxicity study.

^c PR = promoter studies.

^d Catalase activity (10⁻⁴ k/mg protein).

^e Duodenal tumors consisting of hyperplasia, adenomas, and carcinomas.

^f MNNG = 1-methyl-3-nitro-1-nitrosoguanidine (CAS no. 70-25-7).

perhydroxyl ions, and superoxide anions formed from hydrogen peroxide are capable of attacking DNA, the genotoxic potential of hydrogen peroxide is dependent on the accessibility of free radicals to target DNA. This may explain why hydrogen peroxide induces genotoxicity in the presence of metabolizing enzymes neither *in vitro* nor *in vivo*. Tooth whiteners containing carbamide peroxide were mutagenic in certain bacterial strains and non-mutagenic in the presence of additional activating enzymes. Several *in vivo* studies addressing the formation of micronuclei in bone marrow cells and sister chromatide exchange after exposure to carbamide-peroxide-containing products revealed no genotoxic effects.

Data on animal experiments evaluating long-term effects of the oral administration of hydrogen peroxide are given in Table 3. A dose-dependent increased incidence of duodenal hyperplasia was observed in a study where 0.1% and 0.4% hydrogen peroxide was administered to mice *via* drinking water for 100 days (Ito *et al.*, 1981). In addition, the number of adenomas and carcinomas increased in the duodenum of the exposed groups, but not in a dose-related manner (Ito *et al.*, 1981). In another study, mice were given 0.4% hydrogen peroxide in the drinking water for up to 700 days. Benign and malignant lesions were found in the stomach and duodenum after 90 days' exposure (Ito *et al.*, 1982). The incidence did not increase with exposure time, but more severe lesions were observed later in the experiment. The stomach lesions regressed completely after an exposure-free period of 10-30 days, but some of the duodenal lesions persisted. Strains with different catalase activity and provided to mice with 0.4% hydrogen peroxide in the drinking water resulted in tumor incidence inversely related to the catalase activity (Ito *et al.*, 1984). In mice, topical application of 15% hydrogen peroxide in acetone on the skin for 25 wks resulted in an increased number of papillomas in the treated group, but no malignant changes were observed in mice fol-

lowed for 50 wks (Klein-Szanto and Slaga, 1982).

Hydrogen peroxide did not promote MNNG (1-methyl-3-nitro-1-nitrosoguanidine) (CAS no. 70-25-7)-initiated gastric tumours in rats, but an increased number of forestomach papillomas and fundus hyperplasia were observed in animals receiving MNNG, food supplemented with 10% sodium chloride, and drinking water with 1% hydrogen peroxide *ad libitum* for 7 wks (Takahashi *et al.*, 1986). Painting of the hamster cheek pouch with DMBA (7,12-dimethylbenz[a]anthracene) (CAS no. 57-97-6) in combination with 3% or 30% hydrogen peroxide showed that 30% hydrogen peroxide had a promoting effect on DMBA carcinogenesis (Weitzman *et al.*, 1986). A study on the tumor-promoting effects of hydrogen peroxide in mice *via* dermal application of 5 to 15% hydrogen peroxide in acetone following initiation with DMBA showed increased incidence of skin papillomas in the treated groups (Klein-Szanto and Slaga, 1982). In other similar experiments in mice, with DMBA as the initiator and 3% and 6% hydrogen peroxide as the promoter, there was no significant increase in the incidence of skin tumors (Shamberger, 1972; Bock *et al.*, 1975; Kurokawa *et al.*, 1984), although epidermal hyperplasia was evident in most treated mice in one of the experiments (Kurokawa *et al.*, 1984). Skin painting with DMBA and 5% carbamide peroxide in water did not result in tumors after 56 wks of the promoting stimulus (Bock *et al.*, 1975). Increased proliferation of gingival epithelial cells was observed in biopsies taken from patients after a five-week period of bleaching with 10% carbamide peroxide (da Costa Filho *et al.*, 2002).

Based on the aforementioned studies, hydrogen peroxide was shown to have a weak local carcinogenic-inducing potential. The mechanism is unclear, but a genotoxic action cannot be excluded, since free radicals formed from hydrogen peroxide are capable of attacking DNA. Several studies of DMBA carcinogenesis in mice skin and hamster cheek pouch indicate that

hydrogen peroxide may act as a tumor-promoter (Klein-Szanto and Slaga, 1982; Weitzman *et al.*, 1986).

The International Agency for Research on Cancer (IARC) concluded that there is limited evidence in experimental animals and inadequate evidence in humans for the carcinogenicity of hydrogen peroxide and classified the chemical into Group 3: Unclassifiable as to carcinogenicity to humans (IARC, 1999). Recently, the genotoxic potential of hydrogen peroxide in oral health products has been evaluated (SCCNFP, 1999). It appears unlikely that oral health products containing or releasing hydrogen peroxide up to 3.6% H₂O₂ will enhance cancer risk in individuals except in those who have an increased risk of oral cancer due to tobacco use, alcohol abuse, or genetic predisposition (SCCNFP, 1999). To evaluate higher concentrations of hydrogen peroxide was not the task of the committee.

(V-6) TOXICITY OF HYDROGEN PEROXIDE AND CARBAMIDE PEROXIDE

Case reports of human exposure

The acute effects of hydrogen peroxide ingestion are dependent on the amount ingested and the concentration of the hydrogen peroxide solution. The outcomes of accidental ingestion, or intentional ingestion for suicide, of solutions of 10% hydrogen peroxide and higher were more severe than those seen at lower concentrations (Dickson and Caravati, 1994). Accidental ingestion of 35% hydrogen peroxide has resulted in several fatal or near-fatal poisonings (Giusti, 1973; Giberson *et al.*, 1989; Humberston *et al.*, 1990; Christensen *et al.*, 1992; Sherman *et al.*, 1994; Litovitz *et al.*, 1995; Ijichi *et al.*, 1997). These individuals vomited, were cyanotic, and experienced convulsions and respiratory failure (Giberson *et al.*, 1989). Cerebral infarction and ischemic changes of the heart due to gas embolism have also been observed (Rackoff and Merton, 1990; Christensen *et al.*, 1992; Luu *et al.*, 1992; Cina *et al.*, 1994; Sherman *et al.*, 1994; Ijichi *et al.*, 1997). Young children are at high risk for accidental ingestion. A two-year-old child died after drinking 100 mL of a 35% hydrogen peroxide solution, which corresponds to a dose of 290 mg hydrogen peroxide/kg BW (Christensen *et al.*, 1992). Also, ingestion of a lower concentration of hydrogen peroxide has resulted in serious injury. Lung edema and diffuse intestinal emphysema were found on autopsy of a 16-month-old child who had swallowed approximately 600 mg hydrogen peroxide/kg BW of a 3% hydrogen peroxide solution. When the child was first seen, white foam emerged from the child's mouth and nose, and the child died 10 hrs later (Cina *et al.*, 1994). Portal venous gas embolism was observed in a two-year-old child after unintentional ingestion of 3% hydrogen peroxide solution (Rackoff and Merton, 1990).

One syringe (3.5 g) of 18% carbamide peroxide yields 210 mg of hydrogen peroxide. Fatal poisoning is therefore not likely even if a two-year-old child (body weight approximately 12 kg) ingests one syringe of bleaching agent. Ulceration of the oral mucosa, esophagus, and stomach is more likely to occur in such a case, accompanied by symptoms such as nausea, vomiting, abdominal distention, and sore throat, as have been reported for other hydrogen peroxide-containing preparations (Dickson and Caravati, 1994). It is therefore important to keep syringes with bleaching agents out of the reach of children, to prevent any possible accident.

Animal studies

Oral LD₅₀ determination is a crude estimate of the toxicity of a

compound (van den Heuvel *et al.*, 1990), but such data are often provided and used for toxicological assessment. The single-dose LD₅₀ values for non-carbopol-containing 10% carbamide peroxide solutions and a carbopol-containing 10% carbamide peroxide solution in mice were found to be 143 mg/kg and 87 mg/kg, respectively (Woolverton *et al.*, 1993). This corresponds to 15 and 9 mg carbamide peroxide *per* kg BW. For hydrogen peroxide, the oral LD₅₀ value was found to be approximately 1600 mg/kg (Ito *et al.*, 1976), but no other studies have confirmed the above findings. In rats, a single oral dose of 5 g/kg BW of proprietary solutions of 10%, 15%, and 35% carbamide peroxide induced a concentration-dependent acute toxicity, and the rats showed respiratory depression, reduced weight gain and water consumption, changes in estrous cycle, and, at necropsy, histological abnormalities of the stomach, including necrotic mucosa and disrupted gastric glands (Cherry *et al.*, 1993). In the highest-concentration group, 3 animals died of gastric hemorrhage and bloating. Six of 36 rats died within 2 hrs after receiving, orally, 5 g/kg BW of a tooth whitener containing 6% hydrogen peroxide (Redmond *et al.*, 1997). After 15 min, the stomach was grossly bloated with gas, and after 2 hrs the blood hematocrit was elevated, and histology revealed injury to the gastric mucosa. The gastric mucosa appeared normal one week later, and the blood chemistry normalized 2 wks after the exposure. In rats, stomach gavage of 15 and 50 mg carbamide peroxide *per* kg BW or 150 and 500 mg of tooth whitener containing 10% carbamide peroxide *per* kg BW resulted in ulceration of the gastric mucosa after 1 hr; the lesions started to heal after 24 hrs (Dahl and Becher, 1995). The ulcerations from the exposure to the tooth-bleaching agent were more pronounced than those observed after a comparable dose of carbamide peroxide. This may be attributed to the hydrophobic nature of the gel and the content of carbopol in the bleaching agent, which likely increases tissue adherence and retards the decomposition of hydrogen peroxide (Dahl and Becher, 1995).

In catalase-deficient mice that were given 100 ppm, 300 ppm, 1000 ppm, or 3000 ppm hydrogen peroxide in distilled water for 13 wks, the "no observed adverse effect level" (NOAEL) was 100 ppm, corresponding to 26 and 37 mg/kg BW/day for males and females, respectively (Weiner *et al.*, 2000). In the 1000- and 3000-ppm groups, small duodenal mucosal hyperplasias were observed; the lesions appeared reversible during a six-week recovery period. In a study of rats given 50 mg/mL hydrogen peroxide by oral gavage 6 times a wk for three months, the NOAEL was found to be 56 mg/kg BW/day (Ito *et al.*, 1976). Deleterious localized effects on the gastric mucosa, decreased food consumption, reduced weight-gain, and blood chemistry changes were observed in the affected animals. Rats exposed daily, by oral gastric tube, to 0.06%-0.6% hydrogen peroxide solutions for 40-100 days, and to doses above the NOAEL (30 mg/kg BW/day), exhibited significant reduction in plasma catalase levels, and, in the highest-dose group, reduced weight-gain and blood chemistry changes were found (Kawasaki *et al.*, 1969).

(V-7) RISK ASSESSMENT OF EXTERNAL TOOTH BLEACHING

Risk assessment is traditionally considered to consist of four steps: the hazard identification, the dose-response relationship, the exposure assessment, and the risk characterization (IPCS, 1999). The risk characterization is founded on a critical comparison of the data on exposure and the dose-response relationship.

The important ingredient in tooth whitening today is hydrogen peroxide. The NOAEL values based on repeated-dose studies with hydrogen peroxide *per os* have been estimated to be from 26 to 56 mg/kg BW/day (Kawasaki *et al.*, 1969; Ito *et al.*, 1976; Weiner *et al.*, 2000). These three studies are consistent in their findings of the "no adverse effect" level, and we have selected 26 mg/kg BW/day for the following risk assessment.

The amount of bleaching agent used for bleaching one arch of teeth has been calculated to be 900 mg *per* application when administered according to the manufacturer's instruction (Dahl and Becher, 1995), and an average of 500 mg *per* application based on clinical experiments (Li, 1996). At least 25% of the bleaching agent administered in bleaching trays is ingested during 2 hrs of bleaching (Matis *et al.*, 2002). We have calculated the exposure to hydrogen peroxide from tooth bleaching and the safety factor using different concentrations of the bleaching agent (Fig. 7). The results are given in Table 4. The safety factor (= NOAEL/exposure) varies between 350 and 55. In risk assessment based on toxicity data derived from animal studies, the minimum accepted safety factor is 100 (Woodward, 1996). This safety factor is not reached in preparations that deliver or contain more than 12.6% H₂O₂ when 500 mg of bleaching agent is used for bleaching one arch. Longer bleaching periods *per* day, multiple applications, bleaching maxillary and mandibular teeth at the same time, and overfilling the tray increase the exposure and reduce the safety factor. For example, if both maxillary and mandibular teeth are bleached at the same time, the minimum required safety factor will not be reached for preparations that contain or deliver more than 7.9% H₂O₂, which corresponds to 22% carbamide peroxide (Budavari *et al.*, 1989). According to the exposure data from a previous evaluation (900 mg/application) (Dahl and Becher, 1995), the concentration of H₂O₂ should not exceed 3.5%, which corresponds to 10% carbamide peroxide (Table 4). Based on the risk assessment, it must be concluded that selection of preparations with a low concentration of carbamide peroxide is recommended for the optimum safety of the patient. In addition, overfilling the tray without removing excess material, biting on the tray, and bleaching both maxillary and

$$\text{Safety factor} = \frac{\text{No observed adverse effect level}}{\text{Exposure}}$$

$$\text{Exposure} = \frac{\text{Amount of solution applied in the tray} \times \text{concentration of H}_2\text{O}_2 \times 25 \% \text{ ingested}}{\text{Body weight (60 kg)}}$$

Figure 7. The formula for calculating the safety factor based on general principles for risk assessment (Woodward, 1996).

mandibular teeth at the same time are not advisable.

(V-8) LEGAL AND ETHICAL ASPECTS OF EXTERNAL TOOTH BLEACHING

In the US, tooth-bleaching agents are included in the acceptance program of the American Dental Association (Burrell, 1997). The evaluation is based on laboratory studies, toxicological studies, and clinical data, and the type of study required for each product is dependent on the composition of the product (American Dental Association, 1998). For products with an ingredient for which safety and efficacy have already been evaluated, laboratory studies are sufficient for the evaluation.

Tooth whiteners are generally regarded in Europe as cosmetic products (EU Commission, 1996). According to the cosmetic regulation, the maximum authorized content or release of hydrogen peroxide in such oral hygiene products is 0.1% (EU Commission, 1992). Tooth-whitening products can also be claimed to be medical devices, and evaluated according to the medical device regulation (EU Commission, 1993). Products granted the EU certification, *i.e.*, the CE marking (CE = *Communauté Européenne*), could be used for tooth bleaching provided that the claims of the manufacturer and the definition of a medical device according to the European regulation are followed. The definition of a medical device includes "material or other article intended by the manufacturer to be used for the purpose of treatment or alleviation of disease, or for the purpose of treatment, alleviation of or compensation for a handicap". At least in Europe, the use of bleaching agents containing

TABLE 4

Calculated Exposures to Hydrogen Peroxide during Two-hour Bleaching of One Arch with Custom-made Tray and the Safety Factors Derived

Preparation	H ₂ O ₂ Concentration ^a	Exposure to H ₂ O ₂ (mg/kg BW/application) ^b	Safety Factor ^c	Exposure to H ₂ O ₂ (mg/kg BW/application) ^d	Safety Factor ^c
Carbamide peroxide 10%	3.6%	0.075	350	0.14	185
Carbamide peroxide 15%	5.4%	0.11	240	0.20	130
Carbamide peroxide 22%	7.9%	0.16	160	0.29	89
Carbamide peroxide 35% ^e	12.6%	0.26	100	0.47	55

^a H₂O₂ concentration determined based on the composition of carbamide peroxide that consists of 36% H₂O₂ (mol w) and 64% urea (Budavari *et al.*, 1989).

^b Exposure based on bleaching 10 teeth with 500 mg bleaching agent (Li, 1996), 25% of the bleaching agent ingested during 2 hrs (Matis *et al.*, 2002), and the WHO body weight estimate (60 kg) (Woodward, 1996).

^c Safety factor = NOAEL/exposure (rounded to nearest 10) (Fig. 7). The NOAEL value is 26 mg/kg BW/day. The minimum acceptable safety factor, based on data derived from animal studies, is 100 (Woodward, 1996).

^d Exposure based on bleaching 10 teeth with 900 mg bleaching agent (Dahl and Becher, 1995), 25% of the bleaching agent ingested during 2 hrs (Matis *et al.*, 2002), and the WHO body weight estimate (60 kg) (Woodward, 1996).

^e This concentration is intended for professional use only. The calculation is included in case the patient uses the preparation at home.

more than 0.1% hydrogen peroxide requires a proper professional diagnosis of a disease or a handicap. Bleaching must therefore be regarded as an alternative to other dental procedures such as laminates and full crown therapy.

(VI) Concluding Remarks

We advocate a more selective use of tooth bleaching and a limitation on its use to patients for whom such treatment could be professionally justified. The need for bleaching solely to achieve a "perfect" smile and a youthful look (Burrell, 1997) is thus questioned. We urge the dental profession to maintain high ethical standards and not to recommend performing cosmetic adjustment of tooth color just to comply with the demand of the patient. Our concerns are based on the lack of large-scale clinical investigations on adverse effects and the limited toxicological data on carbamide peroxide available in peer-reviewed journals. Furthermore, the risk assessment has shown that the minimum accepted safety factors might not be attained in certain clinical situations.

Acknowledgments

Dr. I. Eystein Ruyter, NIOM—Scandinavian Institute of Dental Materials, Norway, is greatly acknowledged for providing data on the chemical reactions of the bleaching agents. This work was presented in part at the 84th Annual Meeting of the NOF-Scandinavian Division of the International Association for Dental Research, Copenhagen, 2001.

REFERENCES

- Abou-Rass M (1998). Long-term prognosis of intentional endodontics and internal bleaching of tetracycline-stained teeth. *Compend Contin Educ Dent* 19:1034-1044.
- Al-Nazhan S (1991). External root resorption after bleaching: a case report. *Oral Surg Oral Med Oral Pathol* 72:607-609.
- American Dental Association (1998). Acceptance program guidelines: home-use tooth whitening products. Council on Scientific Affairs. <http://www.ada.org/prof/prac/stands/whithome.pdf> (read 2002.31.10).
- Anitua E, Zabalegui B, Gil J, Gascon F (1990). Internal bleaching of severe tetracycline discolorations: four-year clinical evaluation. *Quintessence Int* 21:783-788.
- Ari H, Üngör M (2002). In vitro comparison of different types of sodium perborate used for intracoronal bleaching of discoloured teeth. *Int Endodont J* 35:433-436.
- Baratieri LN, Ritter AV, Monteiro S, de Andrada MAC, Vieira LCC (1995). Nonvital tooth bleaching: guidelines for the clinician. *Quintessence Int* 26:597-608.
- Barghi N (1998). Making a clinical decision for vital tooth bleaching: at-home or in-office? *Compend Contin Educ Dent* 19:831-838.
- Baumgartner JC, Reid DE, Pickett AB (1983). Human pulpal reaction to the modified McInnes bleaching technique. *J Endod* 9:527-529.
- Bitter NC (1998). A scanning electron microscope study of the long-term effect of bleaching agents on the enamel surface in vivo. *Gen Dent* 46:84-88.
- Bjerre LM, LeLorier J (2000). Expressing the magnitude of adverse effects in case-control studies: "the number of patients needed to be treated for one additional patient to be harmed". *Br Med J* 320:503-506.
- Bock FG, Myers HK, Fox HW (1975). Cocarcinogenic activity of peroxy compounds. *J Natl Cancer Inst* 55:1359-1361.
- Brown G (1965). Factors influencing successful bleaching of the discolored root-filled tooth. *Oral Surg Oral Med Oral Pathol Oral Radiol Endod* 20:238-244.
- Budavari S, O'Neil MJ, Smith A, Heckelman PE (1989). The Merck index. An encyclopedia of chemicals, drugs, and biologicals. Rahway, NJ: Merck and Co., Inc.
- Burrell KH (1997). ADA supports vital tooth bleaching. *J Am Dent Assoc* 128(Suppl):3S-5S.
- Caughman WF, Frazier KB, Haywood VB (1999). Carbamide peroxide whitening of nonvital single discolored teeth: case reports. *Quintessence Int* 30:155-161.
- Cherry DV, Bowers DE, Thomas L, Redmond AF (1993). Acute toxicological effects of ingested tooth whiteners in female rats. *J Dent Res* 72:1298-1303.
- Chng HK, Palamara JEA, Messer HH (2002). Effect of hydrogen peroxide and sodium perborate on mechanical properties of human dentin. *J Endod* 28:62-67.
- Christensen DV, Faught WE, Black RE, Woodward GA, Timmons OD (1992). Fatal oxygen embolization after hydrogen peroxide ingestion. *Crit Care Med* 20:543-544.
- Cina SJ, Downs JCU, Conradi SE (1994). Hydrogen peroxide: a source of lethal oxygen embolism. *Am J Forensic Med Pathol* 15:44-50.
- Cohen SC, Chase C (1979). Human pulpal response to bleaching procedures on vital teeth. *J Endod* 5:134-138.
- Cotton FA, Wilkinson G (1972). Oxygen. In: Advances in inorganic chemistry. A comprehensive text. Cotton FA, Wilkinson G, editors. New York: Interscience Publisher, pp. 403-420.
- Cvek M, Lindvall A-M (1985). External root resorption following bleaching of pulpless teeth with oxygen peroxide. *Endod Dent Traumatol* 1:56-60.
- da Costa Filho LCC, da Costa CC, Sória ML, Taga R (2002). Effect of home bleaching and smoking on marginal gingival epithelium proliferation: a histological study in women. *J Oral Pathol Med* 31:473-480.
- Dahl JE, Becher R (1995). Acute toxicity of carbamide peroxide and a commercially available tooth bleaching agent in rats. *J Dent Res* 74:710-714.
- Dickson KF, Caravati EM (1994). Hydrogen peroxide exposure—325 exposures reported to a regional poison control center. *Clin Toxicol* 32:705-714.
- Dishmann MV, Covey DA, Baughan LW (1994). The effects of peroxide bleaching on composite to enamel bond strength. *Dent Mater* 9:33-36.
- Dunn JR (1998). Dentist-prescribed home bleaching: current status. *Compend Contin Educ Dent* 19:760-764.
- ECETOX (1996). European Centre for Ecotoxicology and Toxicology of Chemicals. Hydrogen peroxide OEL criteria document CAS No. 7722-84-1. Special report No. 10.
- Ernst CP, Marroquin BB, Willershausen-Zonnchen B (1996). Effects of hydrogen peroxide-containing bleaching agents on the morphology of human enamel. *Quintessence Int* 27:53-56.
- EU Commission (1992). Fifteenth commission directive 92/86/EEC adapting to technical progress Annexes II, III, IV, V, VI, and VII of Council directive 76/768/EEC on the approximation of the laws of the member states relating to cosmetic products. *Official J Europ Communities* L325:18-22.
- EU Commission (1993). Council directive 93/42/EEC concerning medical devices. *Official J Europ Communities* L169:1-43.
- EU Commission (1996). Written question E-3629/95: subject: ban the use of hydrogen peroxide for surgery use by dentist. *Official J Europ Communities* C109:56-57.
- Freccia WF, Peters DD, Lorton L, Bernier WE (1982). An in vitro comparison of nonvital bleaching techniques in discolored tooth. *J Endod* 8:70-77.
- Friedman S, Rotstein I, Libfelt H, Stabholz A, Heling I (1988). Incidence of external root resorption and esthetic results in 58 bleached pulpless teeth. *Endod Dent Traumatol* 4:23-26.

- Gerlach RW (2000). Shifting paradigms in whitening: introduction of a novel system for vital tooth bleaching. *Compend Contin Educ Dent* 21(Suppl):S4-S9.
- Gimlin DR, Schindler WG (1990). The management of postbleaching cervical resorption. *J Endod* 16:292-297.
- Giberson TP, Kern JD, Pettigrew GV III, Eaves CC Jr, Haynes JF Jr (1989). Near-fatal hydrogen peroxide ingestion. *Ann Emerg Med* 18:778-779.
- Giusti GV (1973). Fatal poisoning with hydrogen peroxide. *Forensic Sci* 2:99-100.
- Glockner K, Hulla H, Ebeleseder K, Städtler PS (1999). Five-year follow-up of internal bleaching. *Braz Dent J* 10:105-110.
- Gökay O, Yilmaz F, Akin S, Tuncbilek M, Ertan R (2000). Penetration of the pulp chamber by bleaching agents in teeth restored with various restorative materials. *J Endod* 26:92-94.
- Goldstein RE (1997). In-office bleaching: where we came from, where we are today. *J Am Dent Assoc* 128(Suppl):11S-15S.
- González-Ochoa JG (2002). Histological changes to dental pulp after vital bleaching with 10% carbamide peroxide (dissertation). Indianapolis, IN: Indiana University School of Dentistry.
- Goon EY, Cohen S, Borer RF (1986). External cervical root resorption following bleaching. *J Endod* 12:414-418.
- Gregus Z, Klaassen CD (1995). Mechanisms of toxicity. In: Cassarett and Doull's Toxicology, the basic science of poisons. Klaassen CD, editor. New York: McGraw-Hill Companies Inc., pp 35-74.
- Grevstad T (1981). Bleking av rotfylte tenner (Bleaching of root-filled teeth). *Nor Tannlægeforen Tid* 91:527-531 (in Norwegian).
- Hägg G (1969). General and inorganic chemistry. Stockholm: Almqvist and Wiksell Förlag AB.
- Harrington CV, Natkin E (1979). External resorption associated with bleaching of pulpless teeth. *J Endod* 5:344-348.
- Hattab FN, Qudeimat MA, al-Rimawi HS (1999). Dental discoloration: an overview. *J Esthet Dent* 11:291-310.
- Haywood VB (1991). Nightguard vital bleaching, a history and product update. Part I. *Esthet Dent Update* 2:63-66.
- Haywood VB (1996). Achieving, maintaining, and recovering successful tooth bleaching. *J Esthet Dent* 8:31-38.
- Haywood VB, Heymann HO (1989). Nightguard vital bleaching. *Quintessence Int* 20:173-176.
- Haywood VB, Leonard RH, Nelson CF, Brunson WD (1994). Effectiveness, side effects and long term status of nightguard vital bleaching. *J Am Dent Assoc* 125:1219-1226.
- Heling I, Parson A, Rotstein I (1995). Effect of bleaching agents on dentin permeability to *Streptococcus faecalis*. *J Endod* 21:540-542.
- Heller D, Skriber J, Lin LM (1992). Effect of intracoronal bleaching on external root resorption. *J Endod* 18:145-148.
- Heymann HO (1997). Conservative concepts for achieving anterior esthetics. *J CA Dent Assoc* 25:437-443.
- Ho S, Goerig AC (1989). An in vitro comparison of different bleaching agents in the discolored tooth. *J Endod* 15:106-111.
- Holmen L, Thylstrup A, Ögaard B, Kragh F (1985). A scanning electron microscopic study of progressive stages of enamel caries in vivo. *Caries Res* 19:355-367.
- Holmstrup G, Palm AM, Lambjerg-Hansen H (1988). Bleaching of discoloured root-filled teeth. *Endod Dent Traumatol* 4:197-201.
- Homewood C, Tyas M, Woods M (2001). Bonding to previously bleached teeth. *Austr Orthodont J* 17:27-34.
- Howell RA (1980). Bleaching discoloured root-filled teeth. *Br Dent J* 148:159-162.
- Humberston CL, Dean BS, Krenzelok EP (1990). Ingestion of 35% hydrogen peroxide. *Clin Toxicol* 28:95-100.
- Hummert TW, Osborne JW, Norling BK, Cardenas HL (1993). Mercury in solution following exposure of various amalgams to carbamide peroxides. *Am J Dent* 6:305-309.
- IARC (1985). International Agency on Research on Cancer. Monographs on the evaluation of carcinogenic risks to humans. Hydrogen peroxide. Vol. 36. Lyon: IARC.
- IARC (1999). International Agency on Research on Cancer. Monographs on the evaluation of carcinogenic risks to humans. Re-evaluation of some organic chemicals, hydrazine and hydrogen peroxide. Vol. 71. Lyon: IARC.
- Ijichi T, Itoh T, Sakai R, Nakaji K, Miyauchi T, Takahashi R, et al. (1997). Multiple brain gas embolism after ingestion of concentrated hydrogen peroxide (see comments). *Neurology* 48:277-279. Comment in: *Neurology* 49:1477-1478.
- IPCS (1999). International programme on chemical safety. Principles for the assessment of risks to human health from exposure to chemicals. Environmental Health Criteria 210. Geneva: World Health Organization.
- Ito A, Watanabe H, Naito M, Nayto Y (1981). Induction of duodenal tumors in mice by oral administration of hydrogen peroxide. *Gann* 72:174-175.
- Ito A, Naito M, Nayto Y, Watanabe H (1982). Induction and characterization of gastroduodenal lesions in mice given continuous oral administration of hydrogen peroxide. *Gann* 73:315-322.
- Ito A, Watanabe H, Naito M, Nayto Y, Kawashima K (1984). Correlation between induction of duodenal tumor by hydrogen peroxide and catalase activity in mice. *Gann* 75:17-21.
- Ito R, Kawamura H, Chang HS, Toda S, Matsuura S, Hidano T, et al. (1976). Safety study on hydrogen peroxide: acute and subacute toxicity. *J Med Soc Toho* 23:531-537.
- Jorgensen MG, Carroll WB (2002). Incidence of tooth sensitivity after home whitening treatment. *J Am Dent Assoc* 133:1076-1082.
- Kawasaki C, Kondo M, Nagayama T, Takeuchi Y, Nagano H (1969). Effects of hydrogen peroxide on the growth of rats. *J Food Hygienic Soc Jpn* 10:68-72.
- Klein-Szanto AJP, Slaga T (1982). Effects of peroxide on rodent skin: epidermal hyperplasia and tumor promotion. *J Invest Dermatol* 79:30-34.
- Kurokawa Y, Takamura N, Matsushima Y, Imazawa T, Hayashi Y (1984). Studies on the promoting and complete carcinogenic activities of some oxidizing chemicals in skin carcinogenesis. *Cancer Lett* 24:299-304.
- Lado EA, Stanley HR, Weisman MI (1983). Cervical resorption in bleached teeth. *Oral Surg Oral Med Oral Pathol* 55:78-80.
- Lai SC, Tay FR, Cheung GS, Mak YF, Carvalho RM, Wei SH, et al. (2002). Reversal of compromised bonding in bleached enamel. *J Dent Res* 81:477-481.
- Latham NL (1986). Postbleaching cervical resorption. *J Endod* 12:262-264.
- Latham NL (1991). Management of a patient with severe post-bleaching cervical resorption. A clinical report. *J Prosthet Dent* 65:603-605.
- Leonard RH (1998). Efficacy, longevity, side effects, and patient perceptions of nightguard vital bleaching. *Compend Contin Educ Dent* 19:766-774.
- Leonard RH, Haywood VB, Phillips C (1997). Risk factors for developing tooth sensitivity and gingival irritation associated with nightguard vital bleaching. *Quintessence Int* 28:527-534.
- Leonard RH, Eagle JC, Garland GE, Matthews KP, Rudd AL, Phillips C (2001). Nightguard vital bleaching and its effect on enamel surface morphology. *J Esthet Rest Dent* 13:132-139.
- Lewinstein I, Hirschfeld Z, Stabholz A, Rotstein I (1994). Effect of hydrogen peroxide and sodium perborate on the microhardness of human enamel and dentin. *J Endod* 20:61-63.
- Li Y (1996). Biological properties of peroxide-containing tooth whiteners. *Food Chem Toxicol* 34:887-904.
- Liebenberg WH (1997). Intracoronal lightening of discolored pulpless teeth: a modified walking bleach technique. *Quintessence Int* 28:771-777.

- Litovitz TL, Felberg L, Soloway RA, Ford M, Geller R (1995). 1994 annual report of the American Association of Poison Control Centers Toxic Exposure Surveillance System. *Am J Emerg Med* 13:551-597.
- Luu TA, Kelley MT, Strauch JA, Avradopoulos K (1992). Portal vein gas embolism from hydrogen peroxide ingestion. *Ann Emerg Med* 21:1391-1393.
- Madison S, Walton R (1990). Cervical root resorption following bleaching of endodontically treated teeth. *J Endod* 16:570-574.
- Martin JH, Bishop JC, Guentherman RH, Dorman HL (1968). Cellular response of gingiva to prolonged application of dilute hydrogen peroxide. *J Periodontol* 39:208-210.
- Matis BA, Yousef M, Cochran MA, Eckert GJ (2002). Degradation of bleaching gels in vivo as a function of tray design and carbamide peroxide concentration. *Oper Dent* 27:12-18.
- Mokhlis GR, Matis BA, Cochran MA, Eckert GJ (2000). A clinical evaluation of carbamide peroxide and hydrogen peroxide whitening agents during daytime use. *J Am Dent Assoc* 131:1269-1277.
- Nathanson D, Parra C (1987). Bleaching vital teeth—a review and clinical study. *Compend Contin Educ Dent* 8:490-498.
- Nutting EB, Poe GS (1963). A new combination for bleaching teeth. *J So CA Dent Assoc* 31:289-291.
- Oltu U, Gürkan S (2000). Effects of three concentrations of carbamide peroxide on the structure of enamel. *J Oral Rehabil* 27:332-340.
- Rackoff WR, Merton DF (1990). Gas embolism after ingestion of hydrogen peroxide. *Pediatrics* 85:593-594.
- Redmond AF, Cherry DV, Bowers DE Jr (1997). Acute illness and recovery in adult female rats following ingestion of a tooth whitener containing 6% hydrogen peroxide. *Am J Dent* 10:268-271.
- Ritter AV, Leonard RH, St Georges AJ, Caplan DJ, Haywood VB (2002). Safety and stability of nightguard vital bleaching: 9 to 12 years post-treatment. *J Esthet Rest Dent* 14:275-285.
- Robertson WD, Melfi RC (1980). Pulpal response to vital bleaching procedures. *J Endod* 6:645-649.
- Rotstein I (1991). In vitro determination and quantification of 30% hydrogen peroxide penetration through dentin and cementum during bleaching. *Oral Surg Oral Med Oral Pathol* 72:602-606.
- Rotstein I, Torek Y, Lewinstein I (1991a). Effect of cementum defects on radicular penetration of 30% H₂O₂ during intracoronal bleaching. *J Endod* 17:230-233.
- Rotstein I, Friedman S, Mor C, Katznelson J, Sommer M, Bab I (1991b). Histological characterization of bleaching-induced external root resorption in dogs. *J Endod* 17:436-441.
- Rotstein I, Zalkind M, Mor C, Tarabeah A, Friedman S (1991c). In vitro efficacy of sodium perborate preparations used for intracoronal bleaching of discolored non-vital teeth. *Endod Dent Traumatol* 7:177-180.
- Rotstein I, Torek Y, Lewinstein I (1991d). Effect of bleaching time and temperature on the radicular penetration of hydrogen peroxide. *Endod Dent Traumatol* 7:196-198.
- Rotstein I, Mor C, Friedmann S (1993). Prognosis of intracoronal bleaching with sodium perborate preparations in vivo: 1-year study. *J Endod* 19:10-12.
- Rotstein I, Mor C, Arwaz JR (1997). Changes in surface levels of mercury, silver, tin, and copper of dental amalgam treated with carbamide peroxide and hydrogen peroxide *in vitro*. *Oral Surg Oral Med Oral Pathol Oral Radiol Endod* 83:506-509.
- Sagel PA, Jeffers ME, Gibb RD, Gerlach RW (2002). Overview of a professional tooth-whitening system containing 6.5% hydrogen peroxide whitening strips. *Compend Contin Educ Dent* 23:9-15.
- SCCNFP (1999). Scientific Committee on Cosmetic Products and Non-Food Products intended for Consumers. Hydrogen peroxide and hydrogen peroxide releasing substances in oral health products. SCCNFP/0058/98. Summary on http://europa.eu.int/comm/food/fs/sc/sccp/out83_en.html and http://europa.eu.int/comm/food/fs/sc/sccp/out89_en.html (read 2002.31.10).
- Schulte JR, Morrisette DB, Gasior EJ, Czajewski MV (1994). The effects of bleaching application time on the dental pulp. *J Am Dent Assoc* 125:1330-1335.
- Seale NS, Wilson CFG (1985). Pulpal response of bleaching of teeth in dogs. *Pediatr Dent* 7:209-214.
- Seale NS, McIntosh JE, Taylor AN (1981). Pulpal reaction to bleaching of teeth in dogs. *J Dent Res* 80:948-953.
- Shamberger RJ (1972). Increase of peroxidation in carcinogenesis. *J Natl Cancer Inst* 48:1491-1496.
- Shannon H, Spencer P, Gross K, Tira D (1993). Characterization of enamel exposed to 10% carbamide peroxide bleaching agents. *Quintessence Int* 24:39-44.
- Sherman SJ, Boyer LV, Sibley WA (1994). Cerebral infarction immediately after ingestion of hydrogen peroxide solution. *Stroke* 25:1065-1067.
- Spasser HF (1961). A simple bleaching technique using sodium perborate. *NY State Dent J* 27:332-334.
- Sun G (2000). The role of lasers in cosmetic dentistry. *Dent Clin North Am* 44:831-850.
- Swift EJ Jr, Perdigão J (1998). Effects of bleaching on teeth and restorations. *Compend Contin Educ Dent* 19:815-820.
- Swift EJ Jr, May KN Jr, Wilder AD Jr, Heymann HO, Bayne SC (1999). Two-year clinical evaluation of tooth whitening using an at-home bleaching system. *J Esthet Dent* 11:36-42.
- Takahashi M, Hasegawa R, Furukawa F, Toyoda K, Sato H, Hayashi Y (1986). Effects of ethanol, potassium metabisulphite, formaldehyde, and hydrogen peroxide on gastric carcinogenesis in rats after initiation with N-methyl-N'-nitro-N-nitrosoguanine. *Gann* 77:118-124.
- Tam L (1999a). Clinical trial of three 10% carbamide peroxide bleaching products. *J Can Dent Assoc* 65:201-205.
- Tam L (1999b). The safety of home bleaching techniques. *J Can Dent Assoc* 65:453-455.
- Thitinanthapan W, Satamanont P, Vongsavan N (1999). *In vitro* penetration of the pulp chamber by three brands of carbamide peroxide. *J Esthet Dent* 11:259-264.
- Truman J (1864). Bleaching of non-vital discoloured anterior teeth. *Dent Times* 1:69-72.
- Vachon C, Vanek P, Friedman S (1998). Internal bleaching with 10% carbamide peroxide in vitro. *Pract Periodont Aesthet Dent* 10:1145-1148, 1150, 1152.
- van den Heuvel MJ, Clark DG, Fielder RJ, Koundakjian PP, Oliver GJ, Pelling D, et al. (1990). The international validation of a fixed-dose procedure as an alternative to the classical LD50 test. *Food Chem Toxicol* 28:469-482.
- Watts A, Addy M (2001). Tooth discolouration and staining: a review of the literature. *Br Dent J* 190:309-315.
- Weiner ML, Freeman C, Trochimowicz H, de Gerlache J, Jacobi S, Malinverno G, et al. (2000). 13-week drinking water toxicity study of hydrogen peroxide with 6-week recovery period in catalase-deficient mice. *Food Chem Toxicol* 38:607-615.
- Weitzman SA, Weitberg AB, Stossel TP, Schwartz J, Shklar G (1986). Effects of hydrogen peroxide on oral carcinogenesis in hamsters. *J Periodontol* 57:685-688.
- Woodward KN (1996). Hazard identification, risk assessment, regulation and legislation. In: Toxicology. Principles and application. Niesink RJM, de Vries J, Hollinger MA, editors. Boca Raton: CRC Press, pp. 414-443.
- Woolverton CJ, Haywood VB, Heymann HO (1993). Toxicity of two carbamide peroxide products used in night vital bleaching. *Am J Dent* 6:310-314.